



Gumboro disease severe swollen



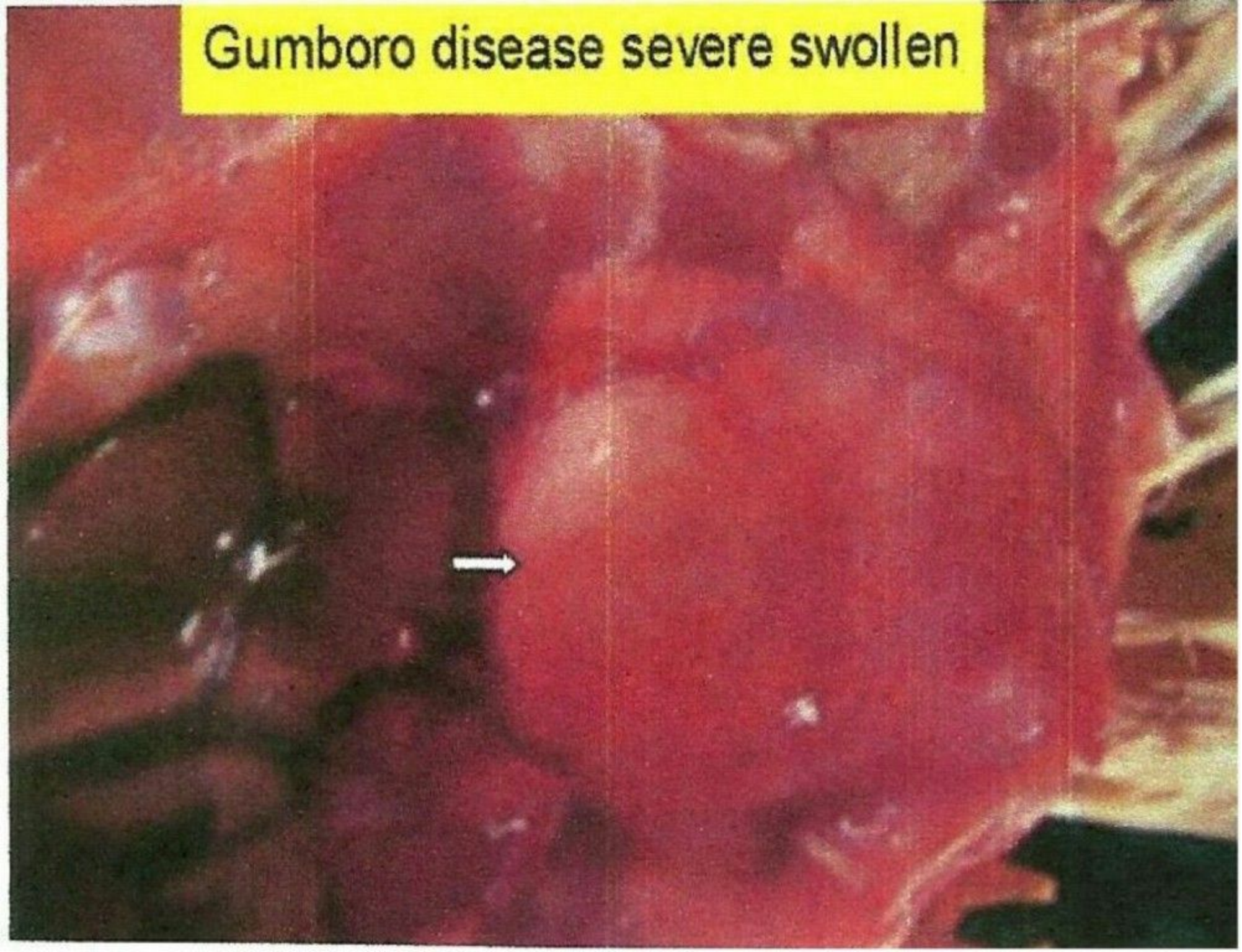

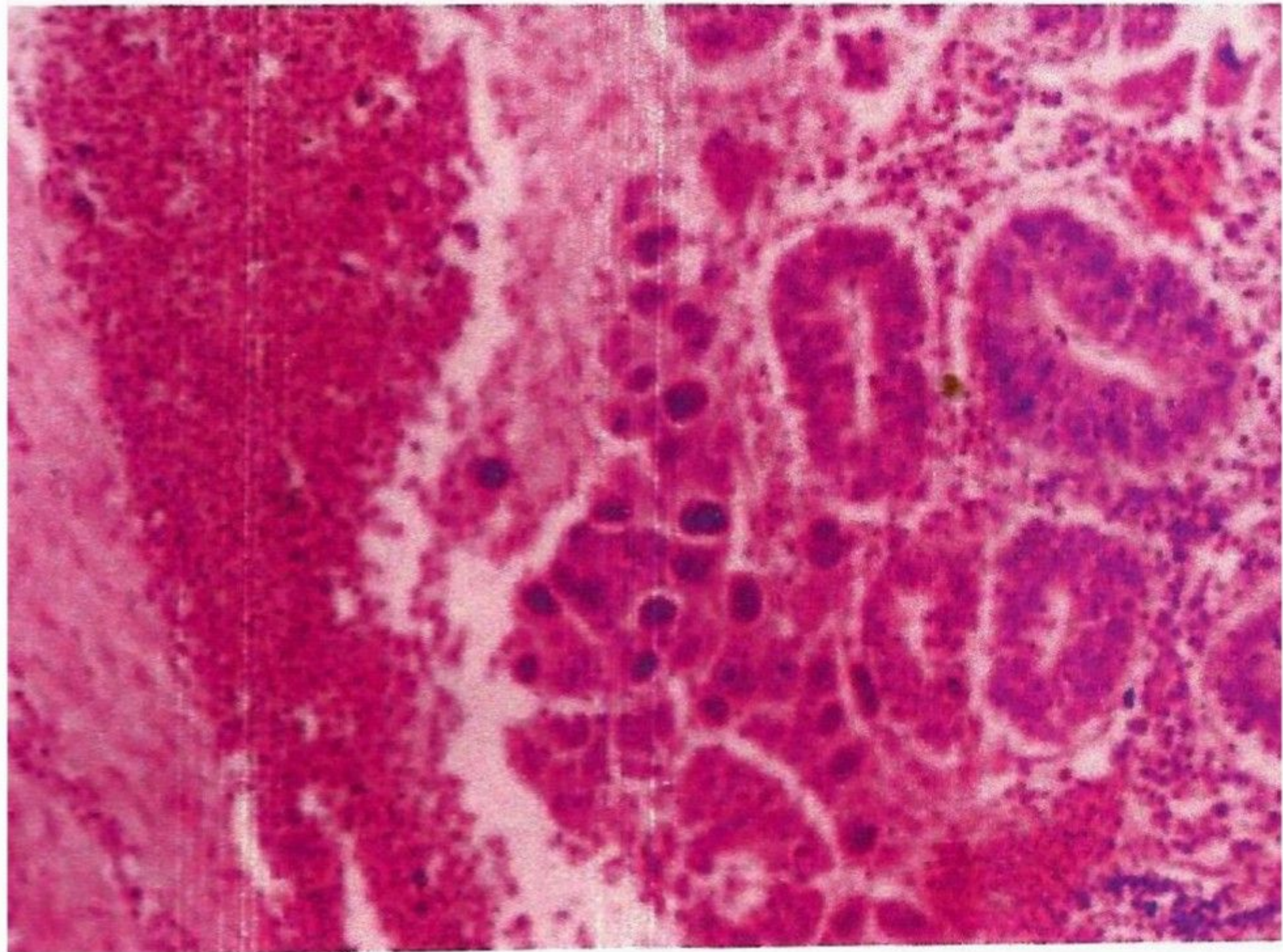

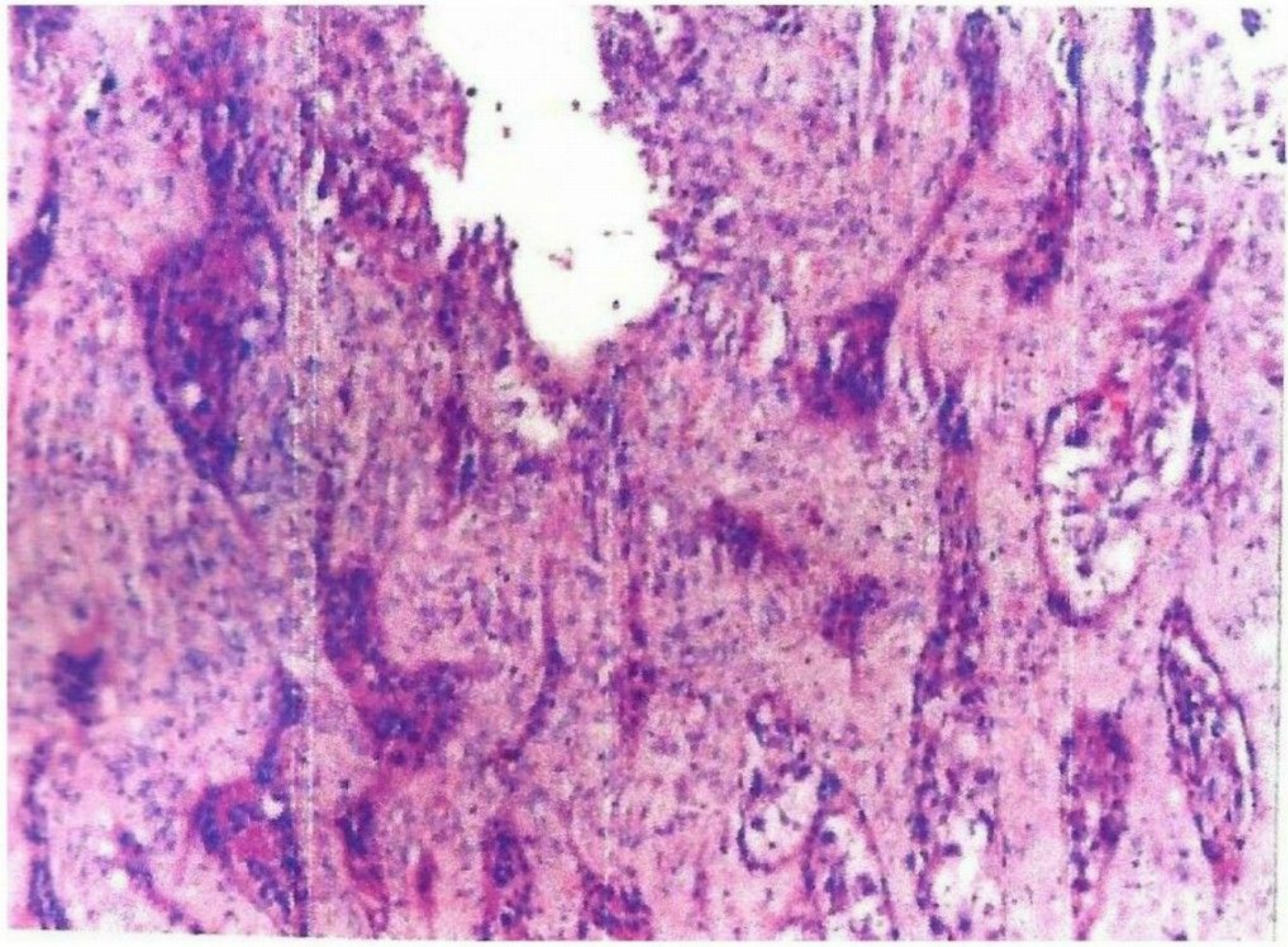

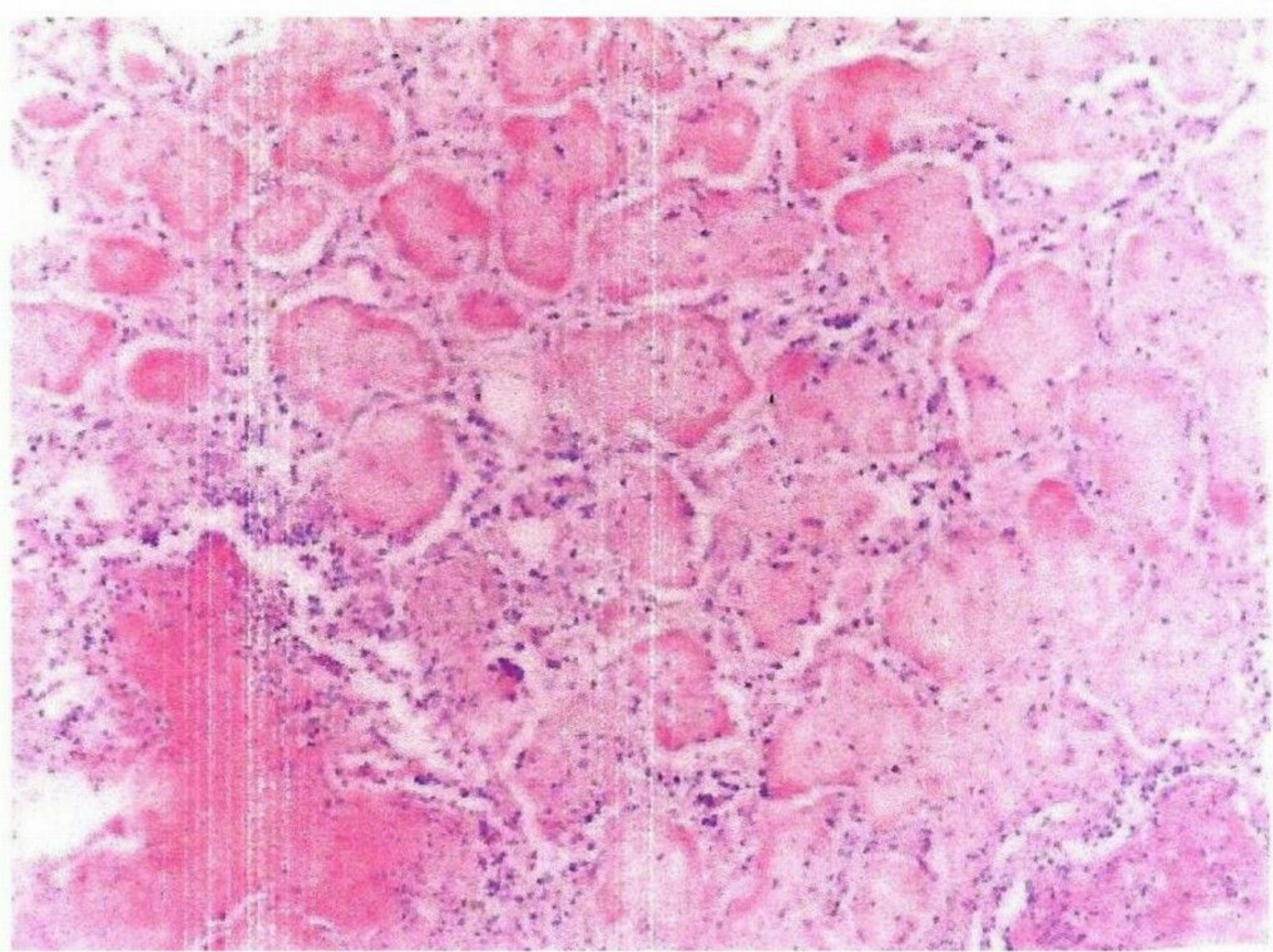

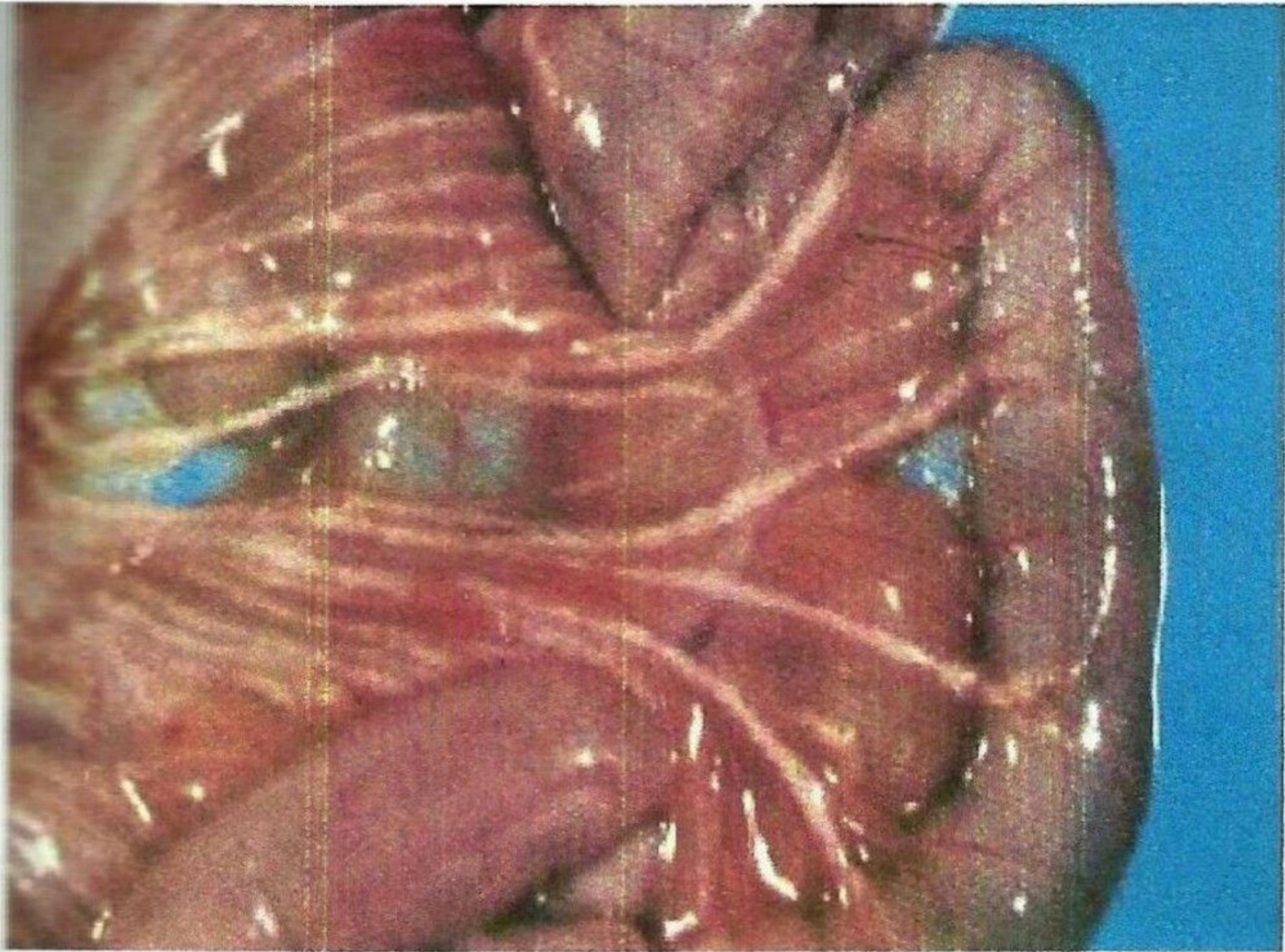

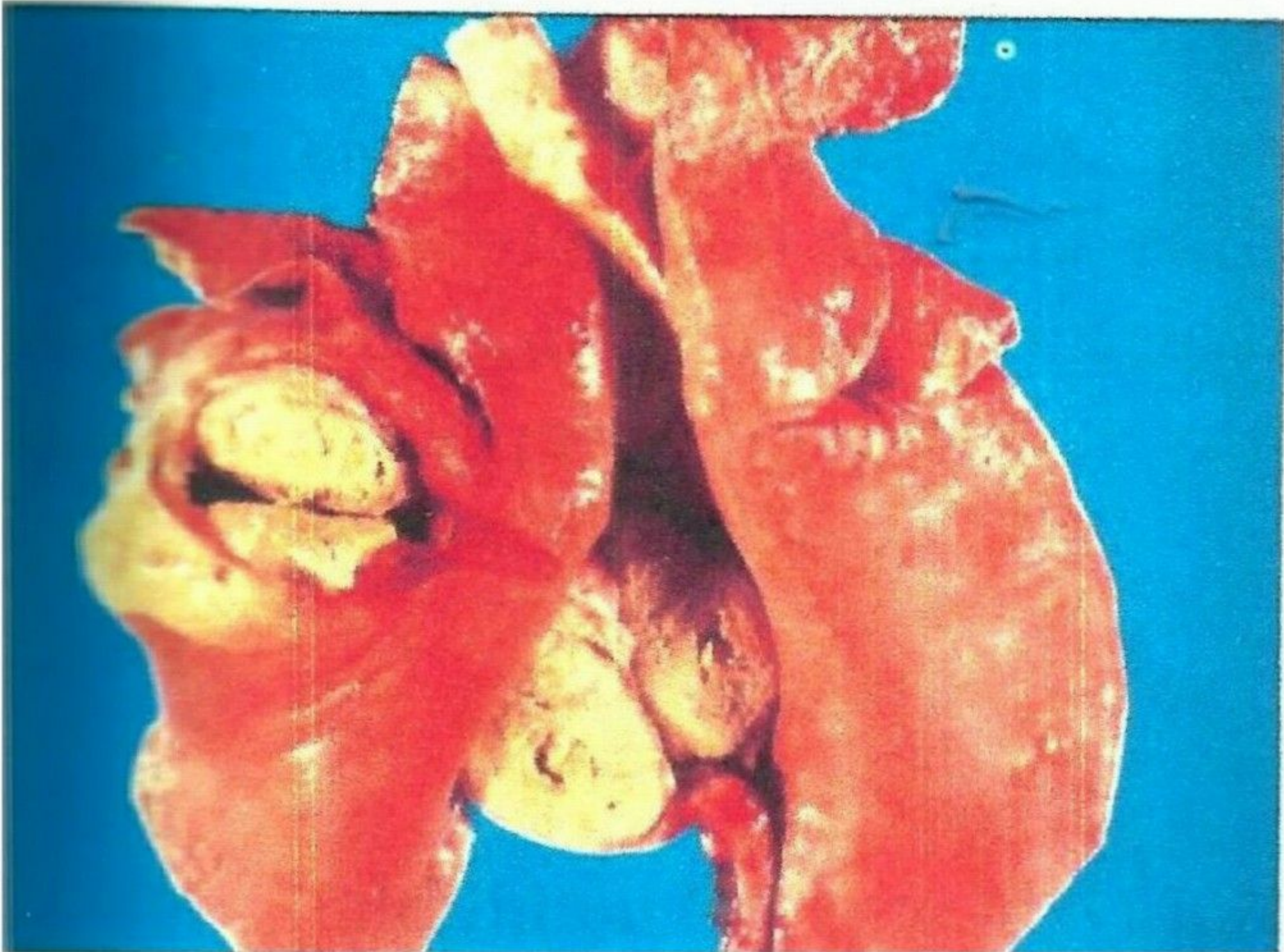

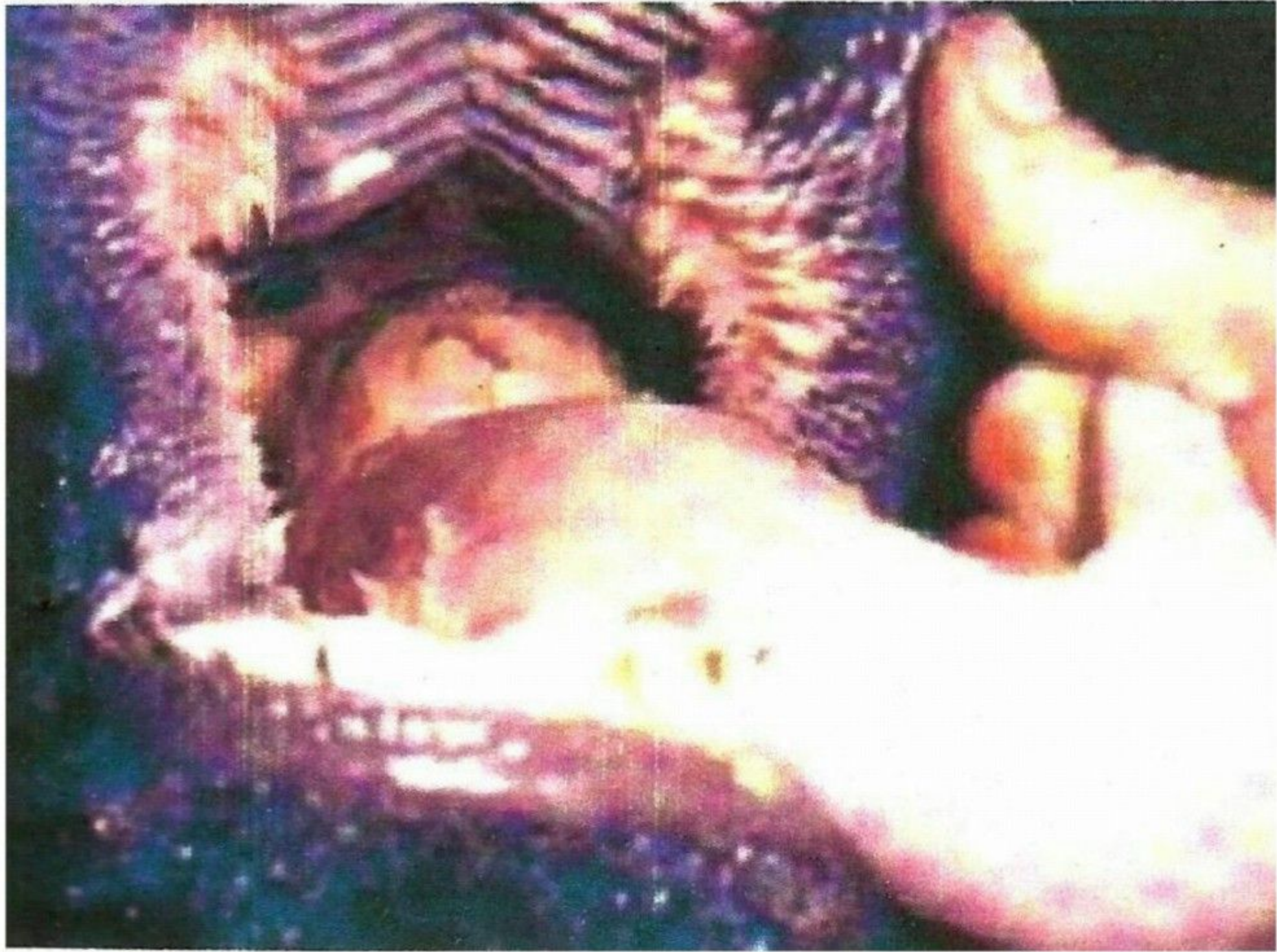

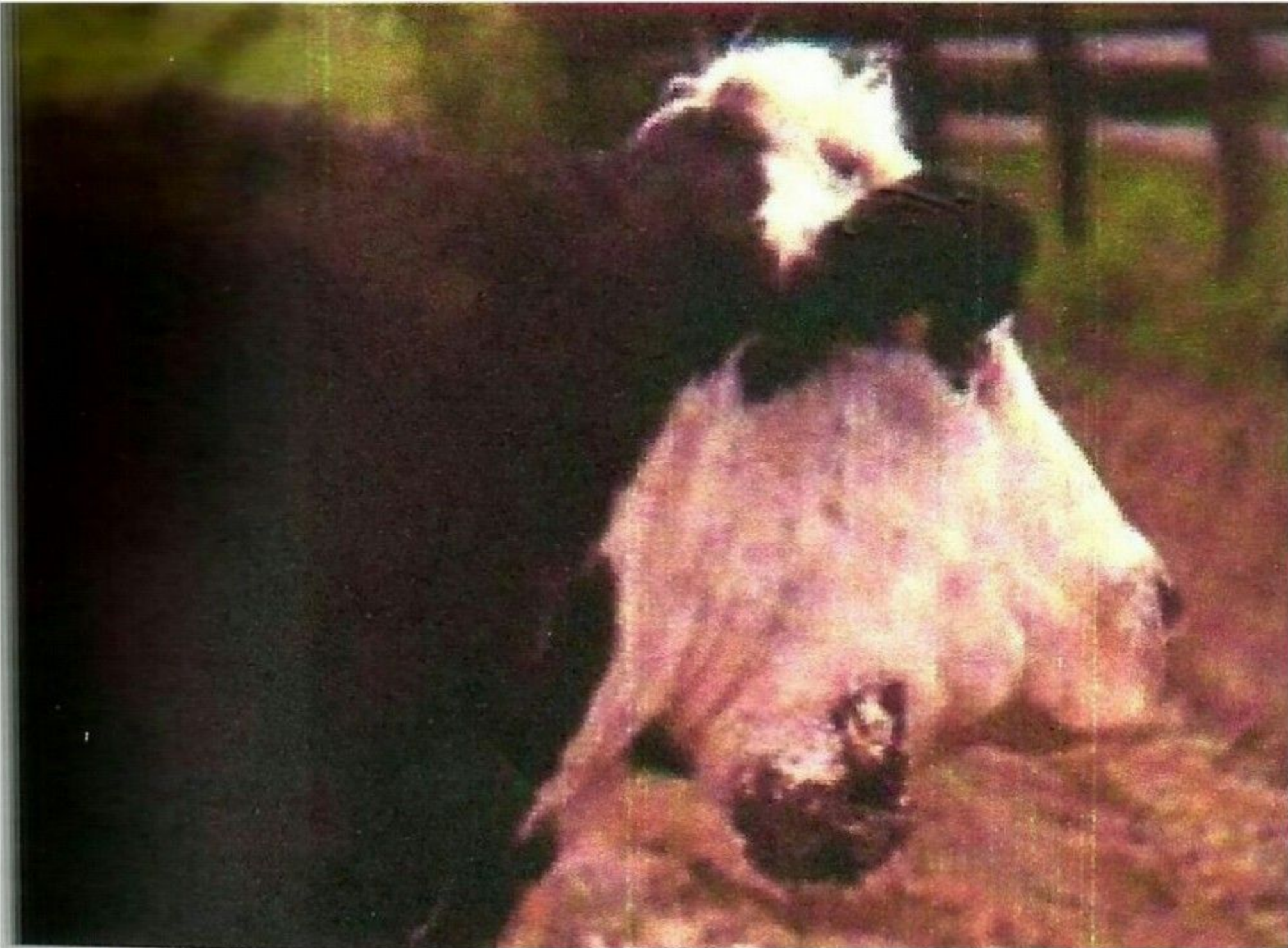

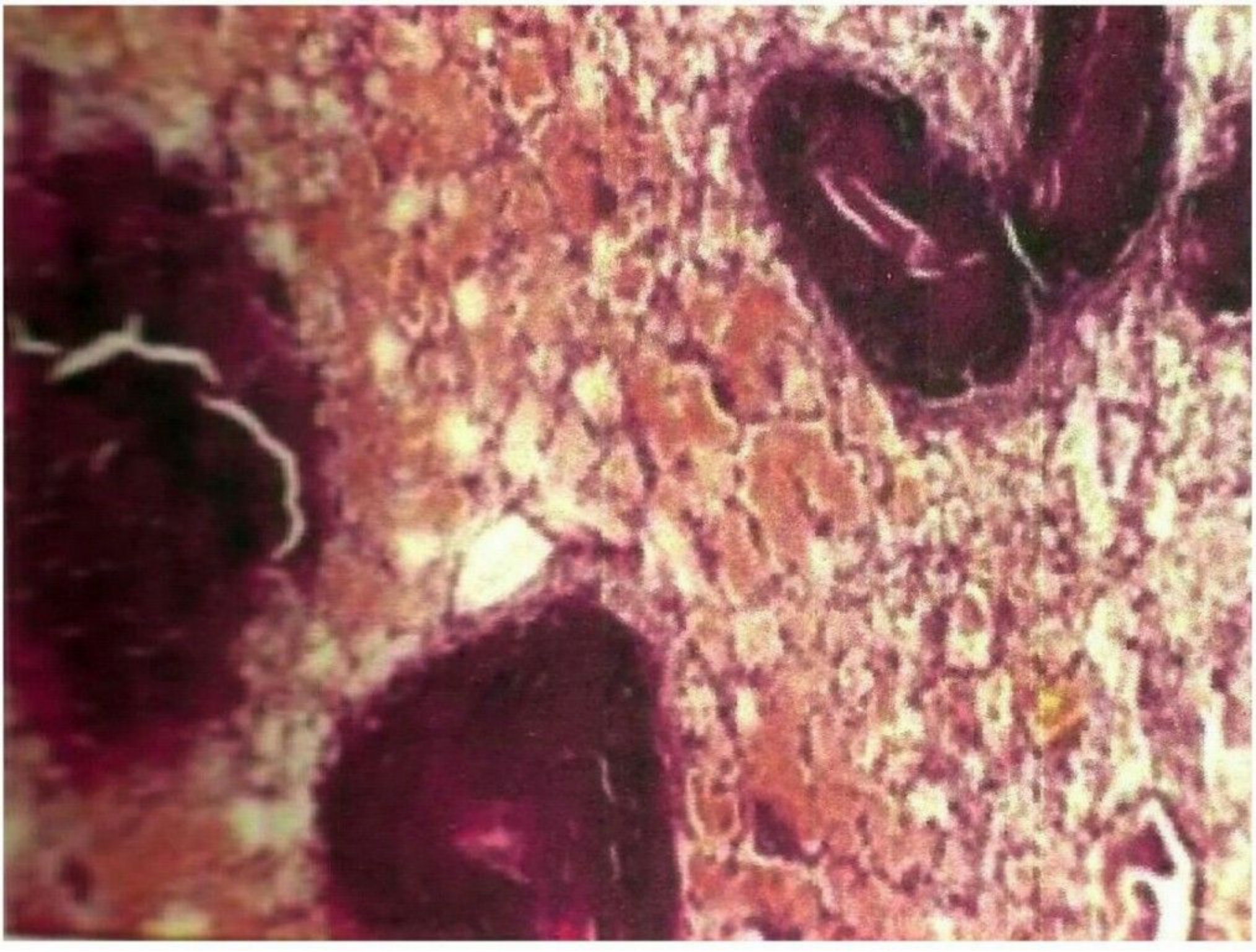

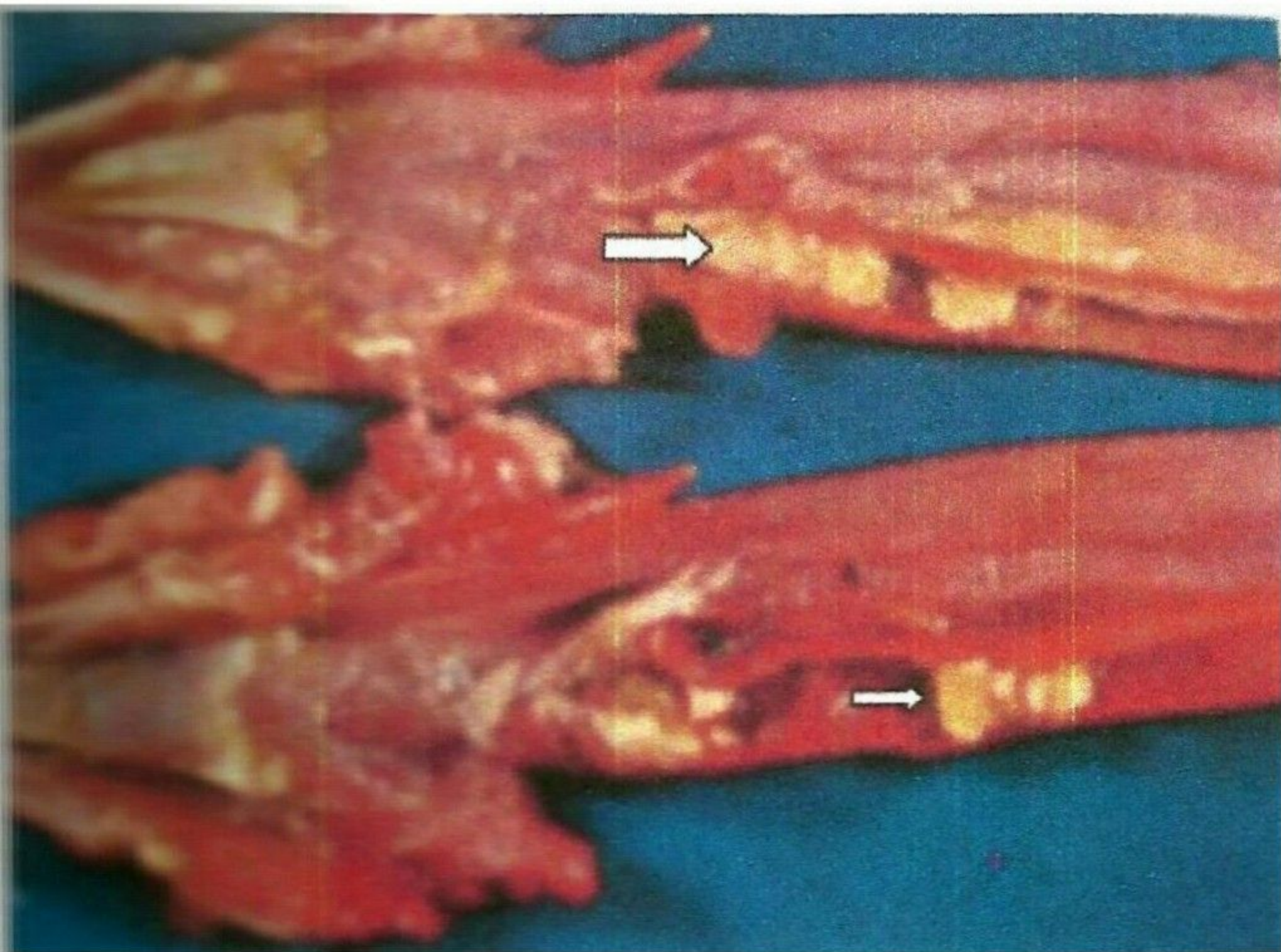

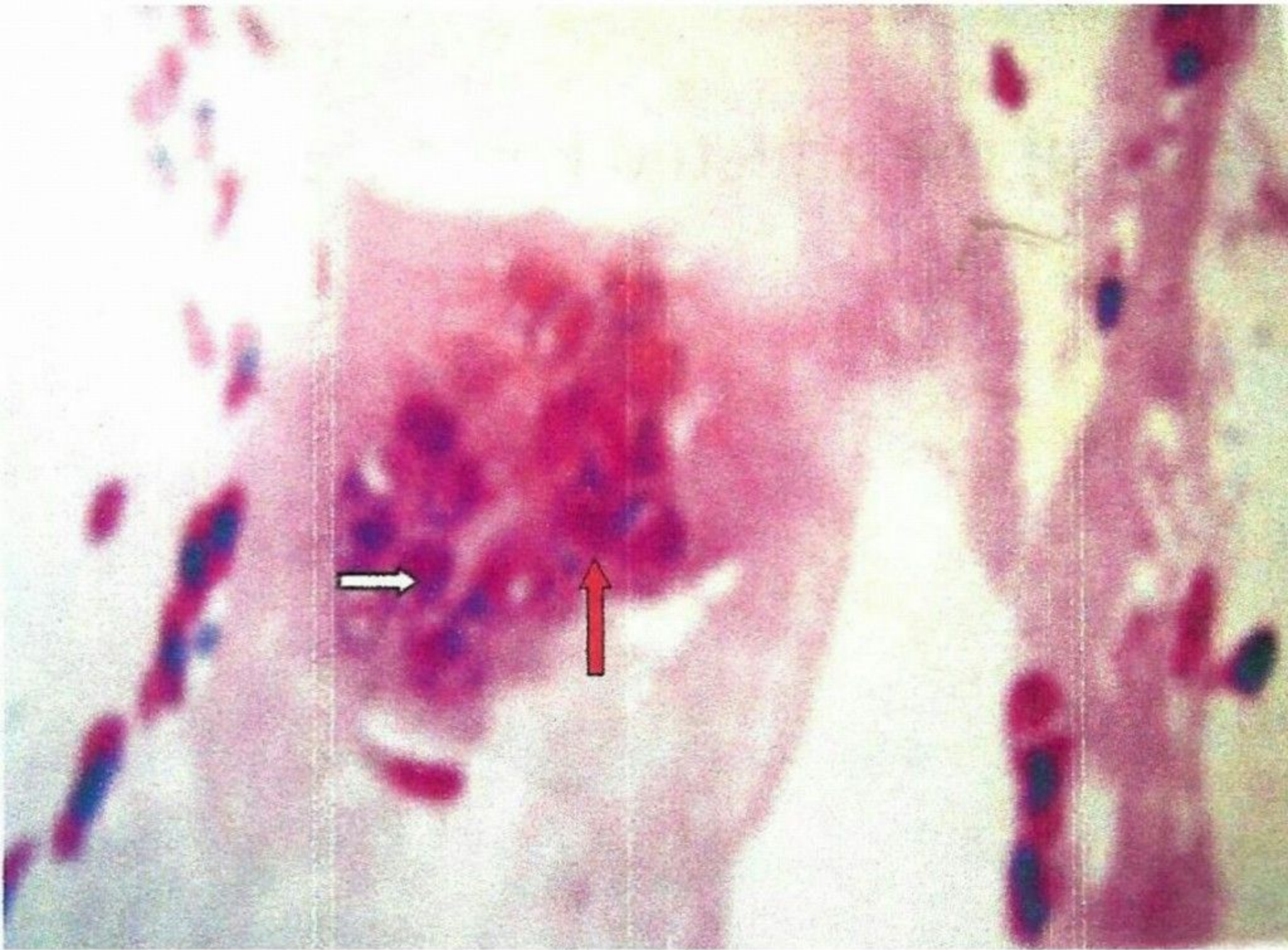

Gumboro disease hemorrhagic bursa



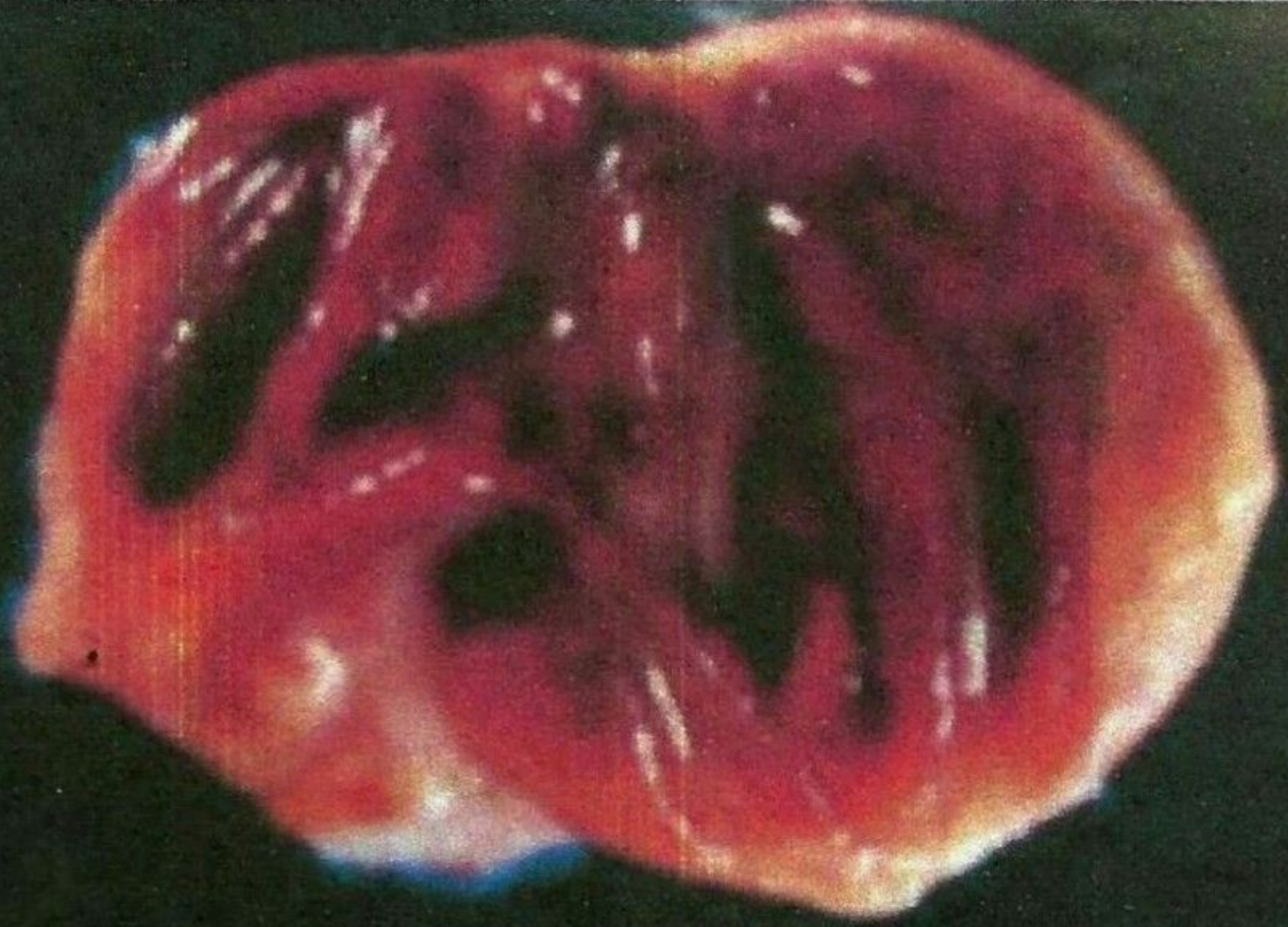

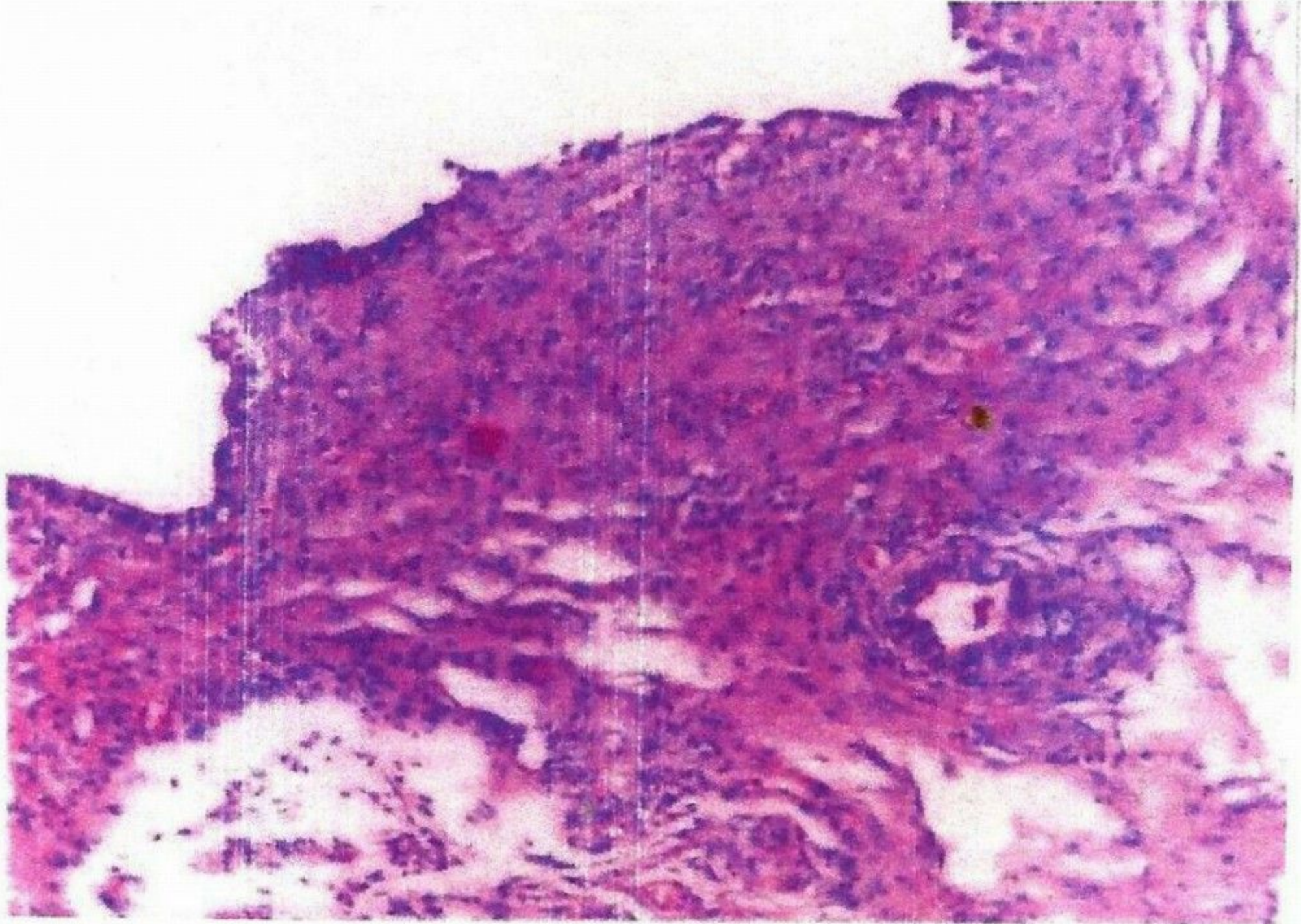

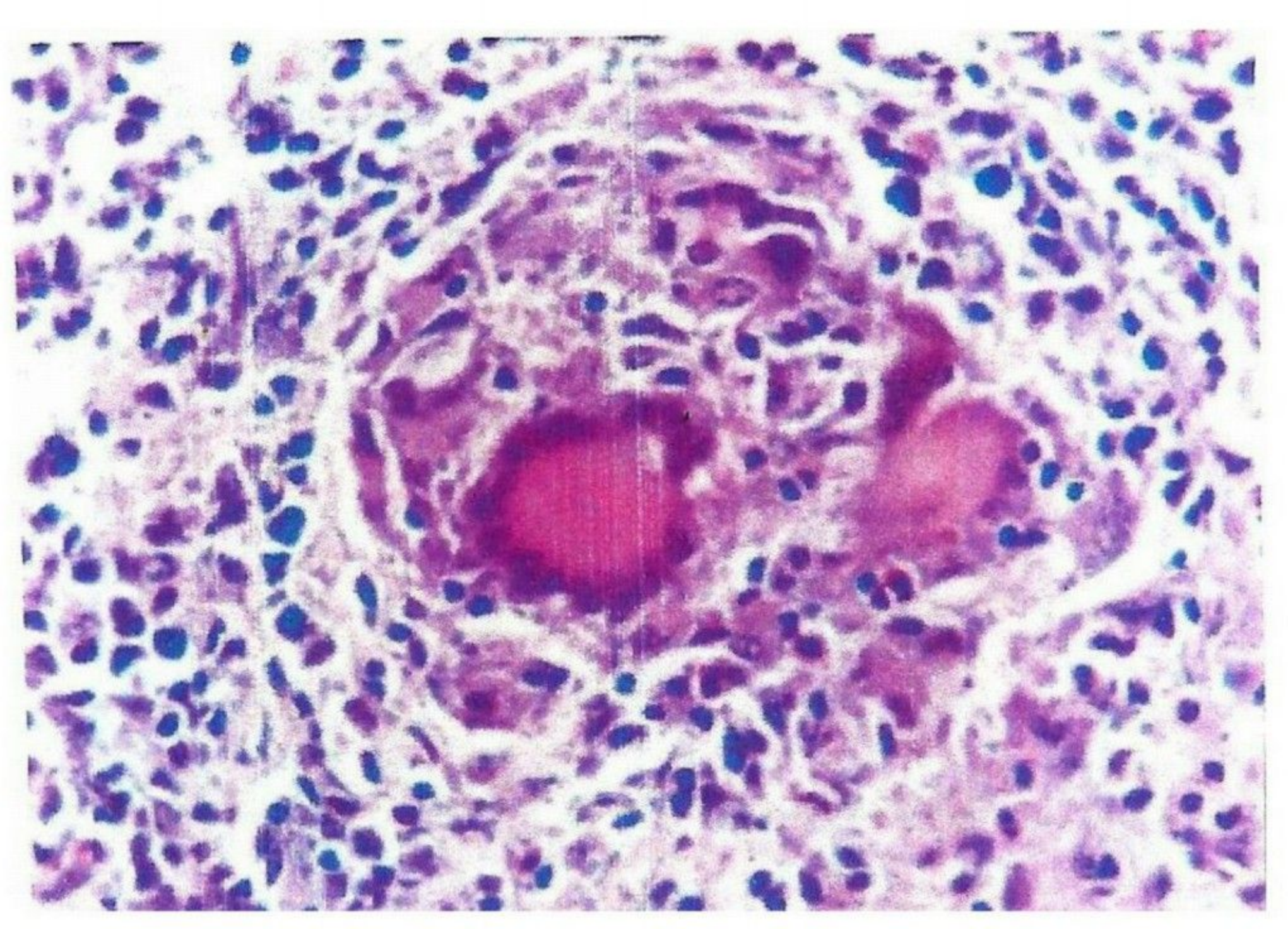

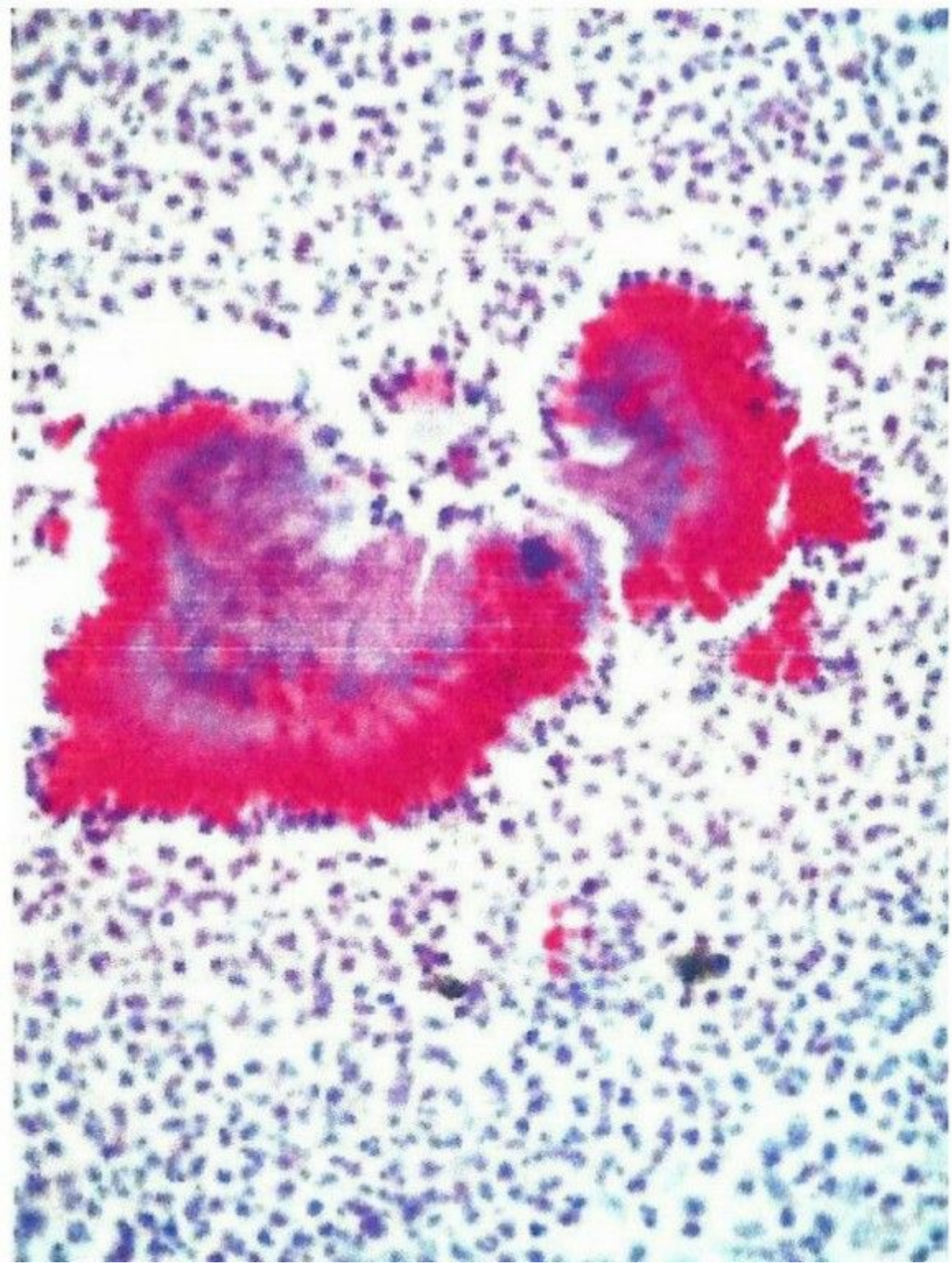

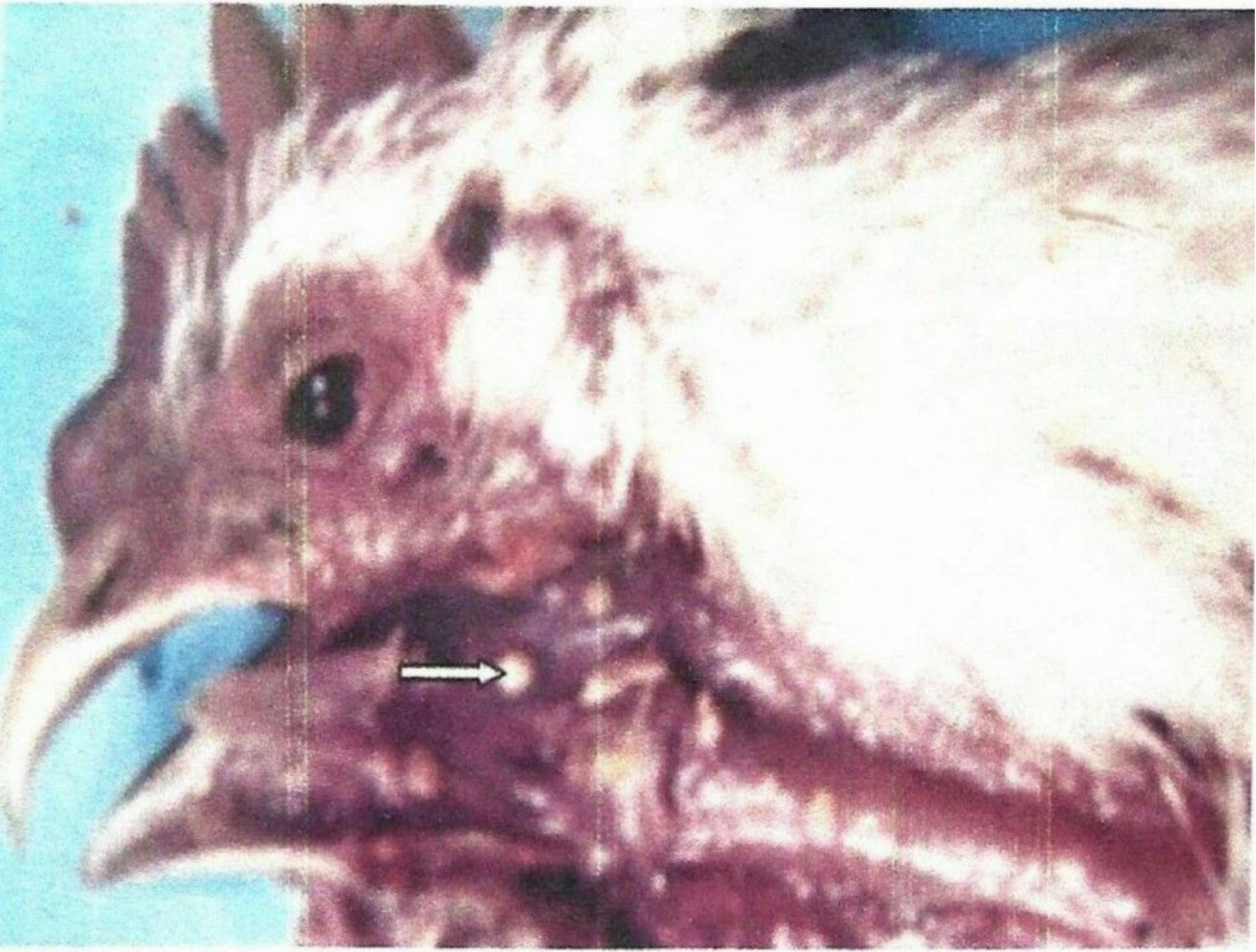

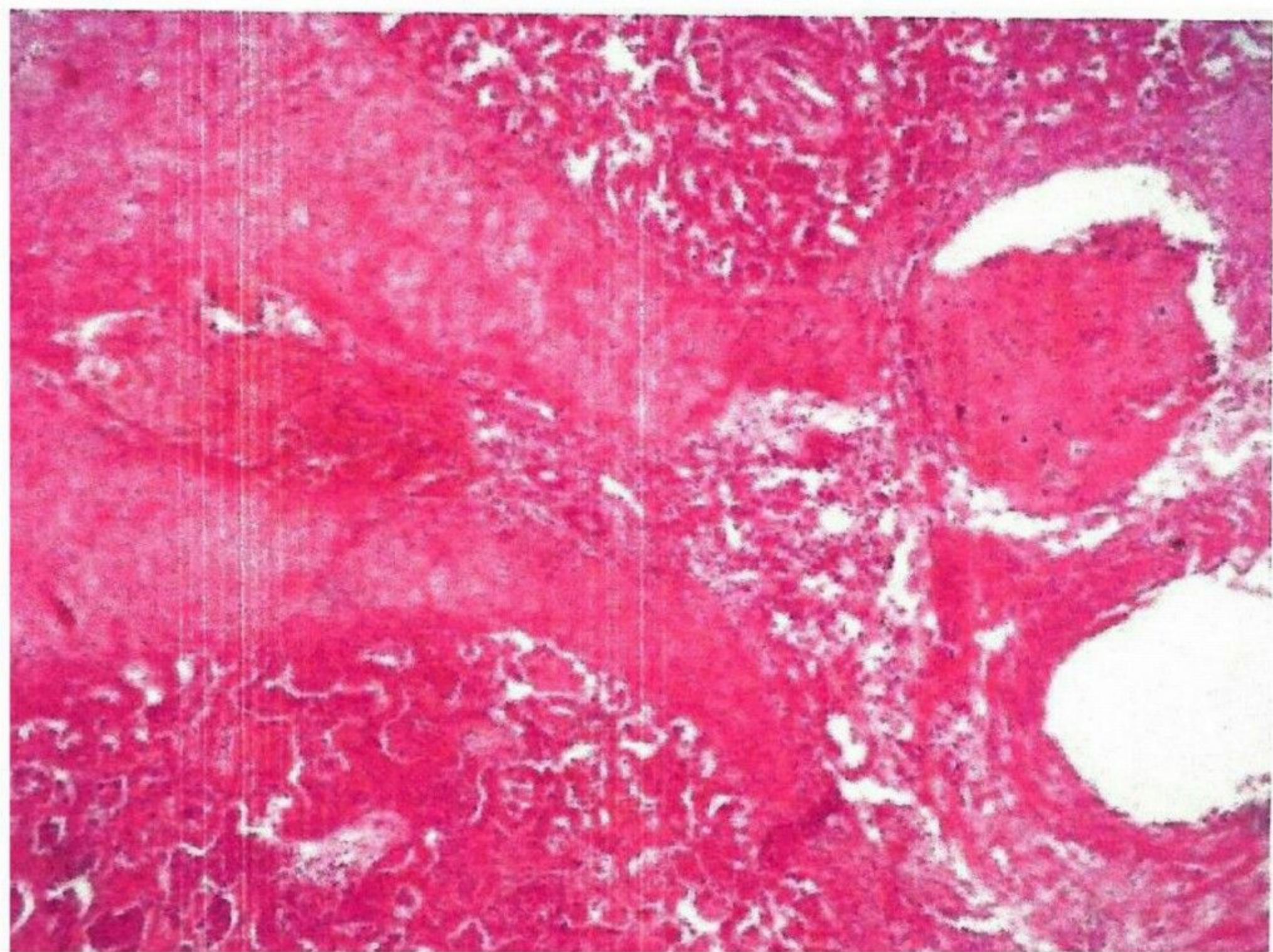

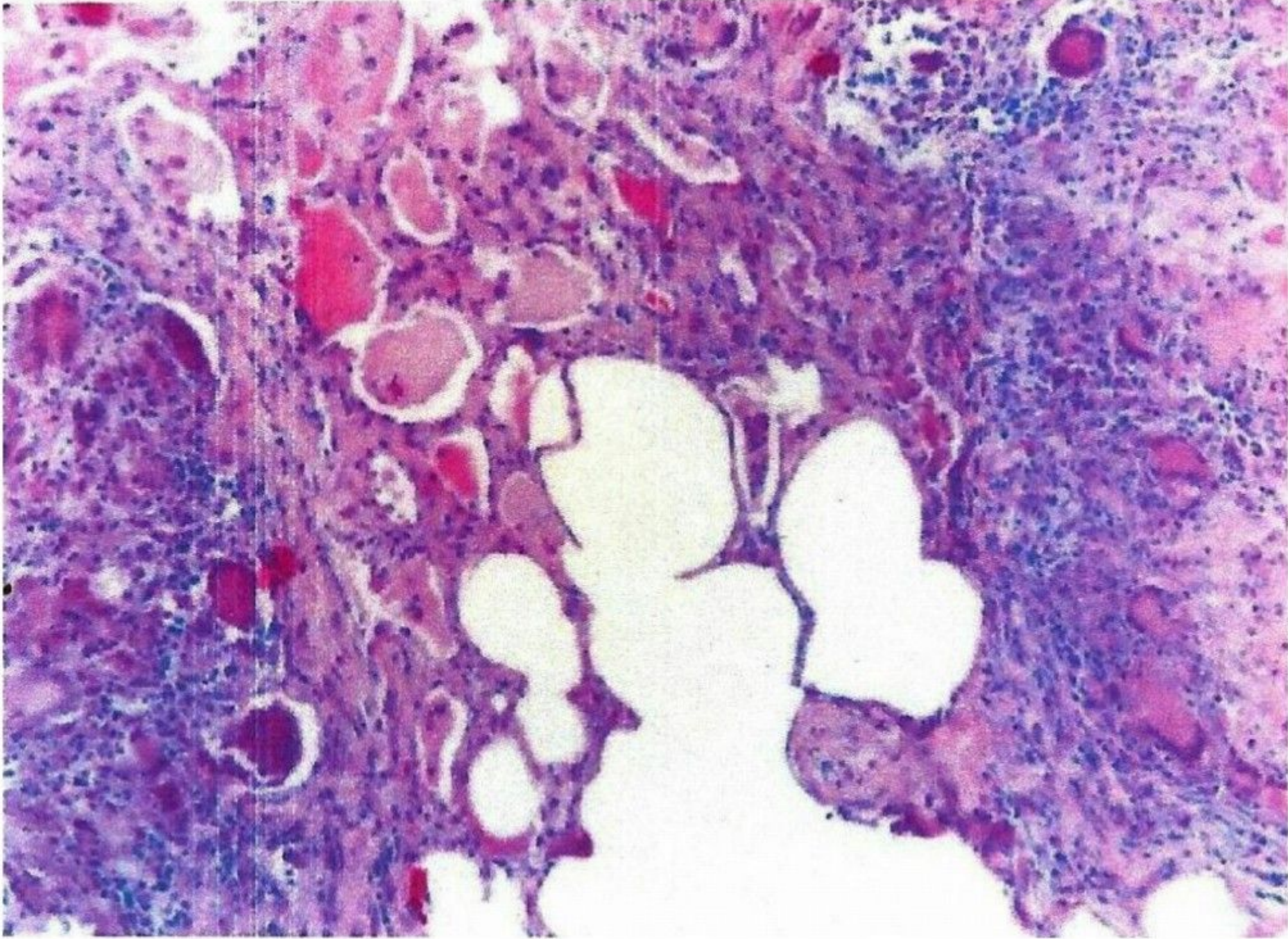

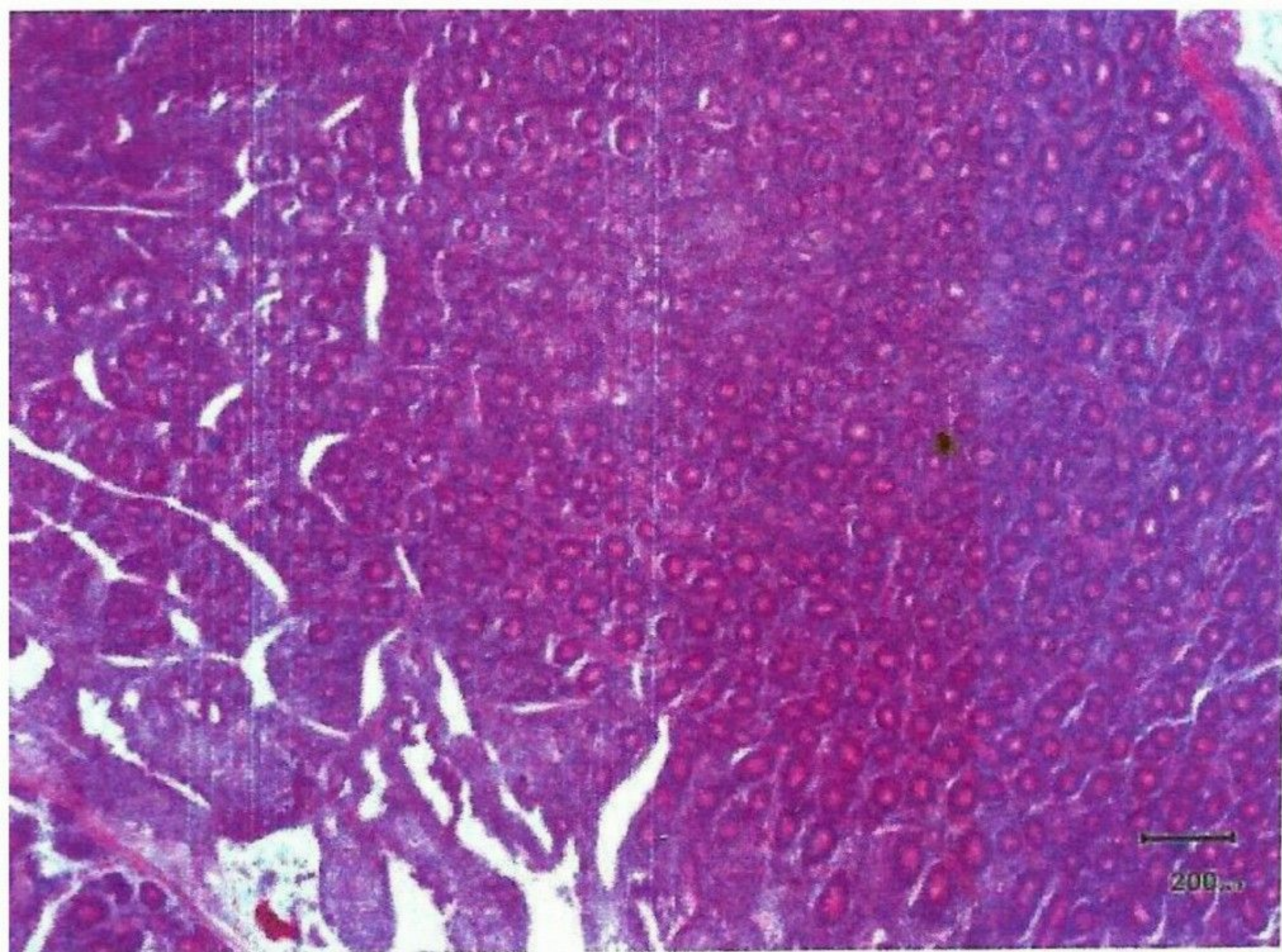

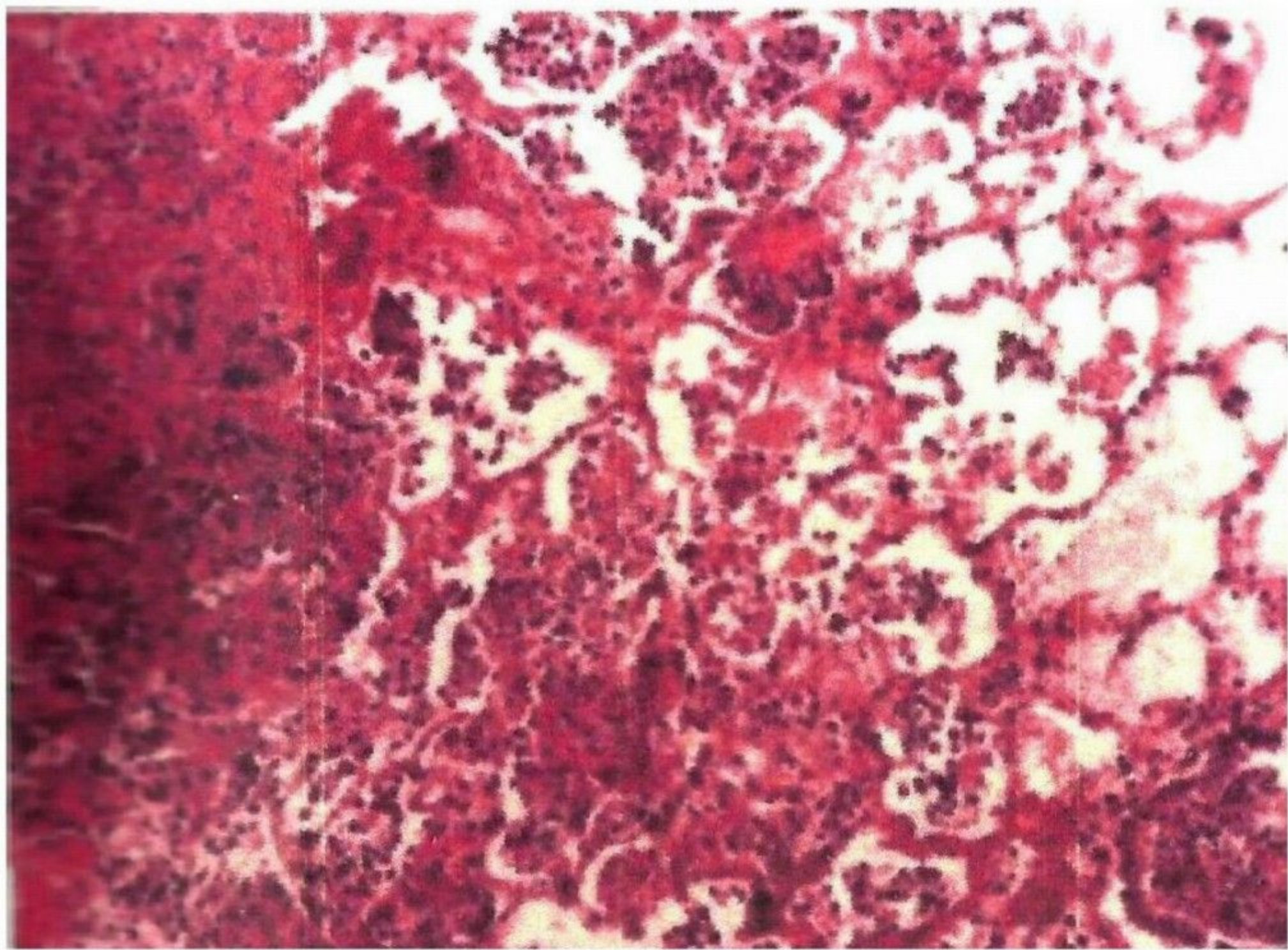

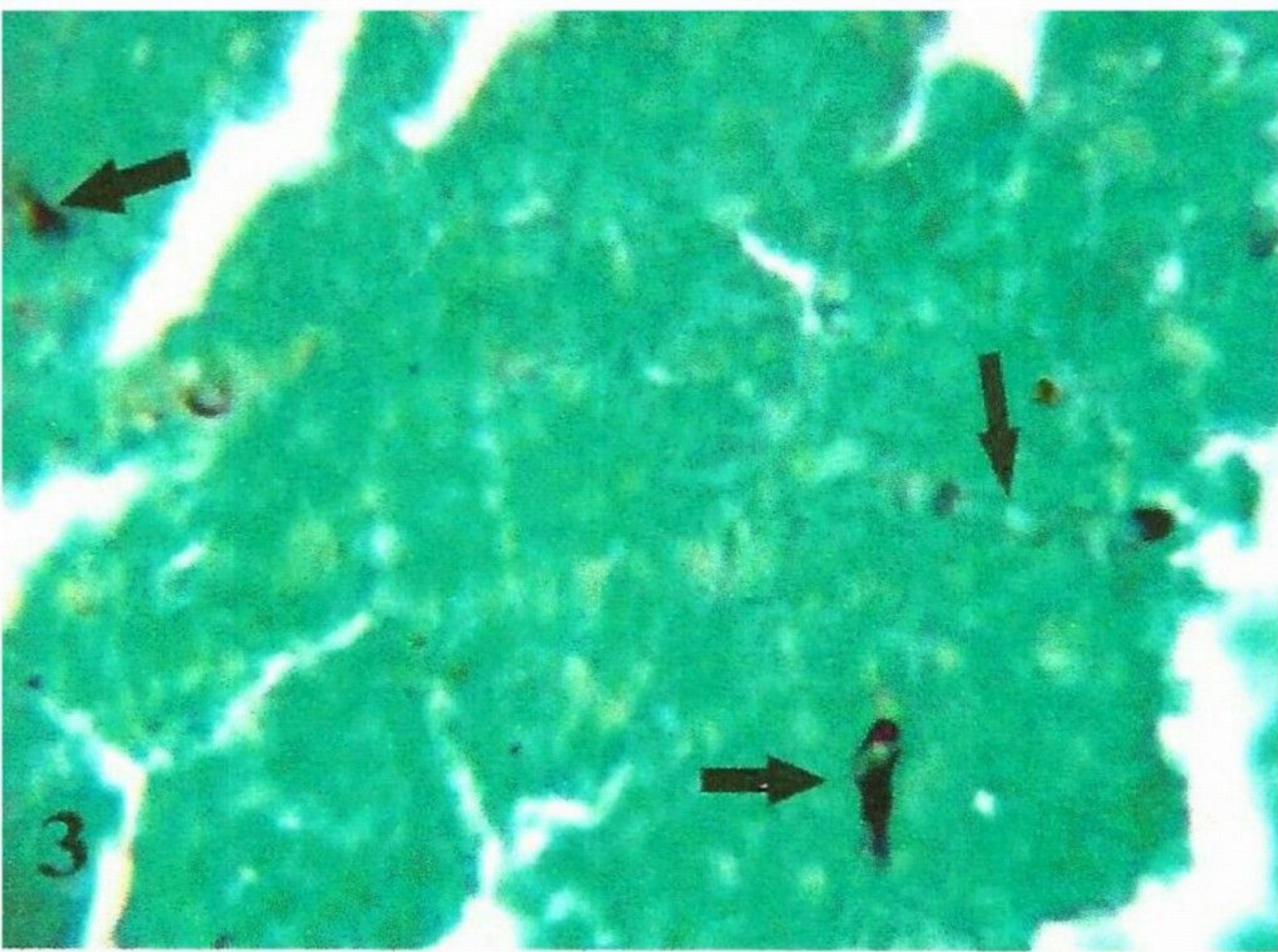

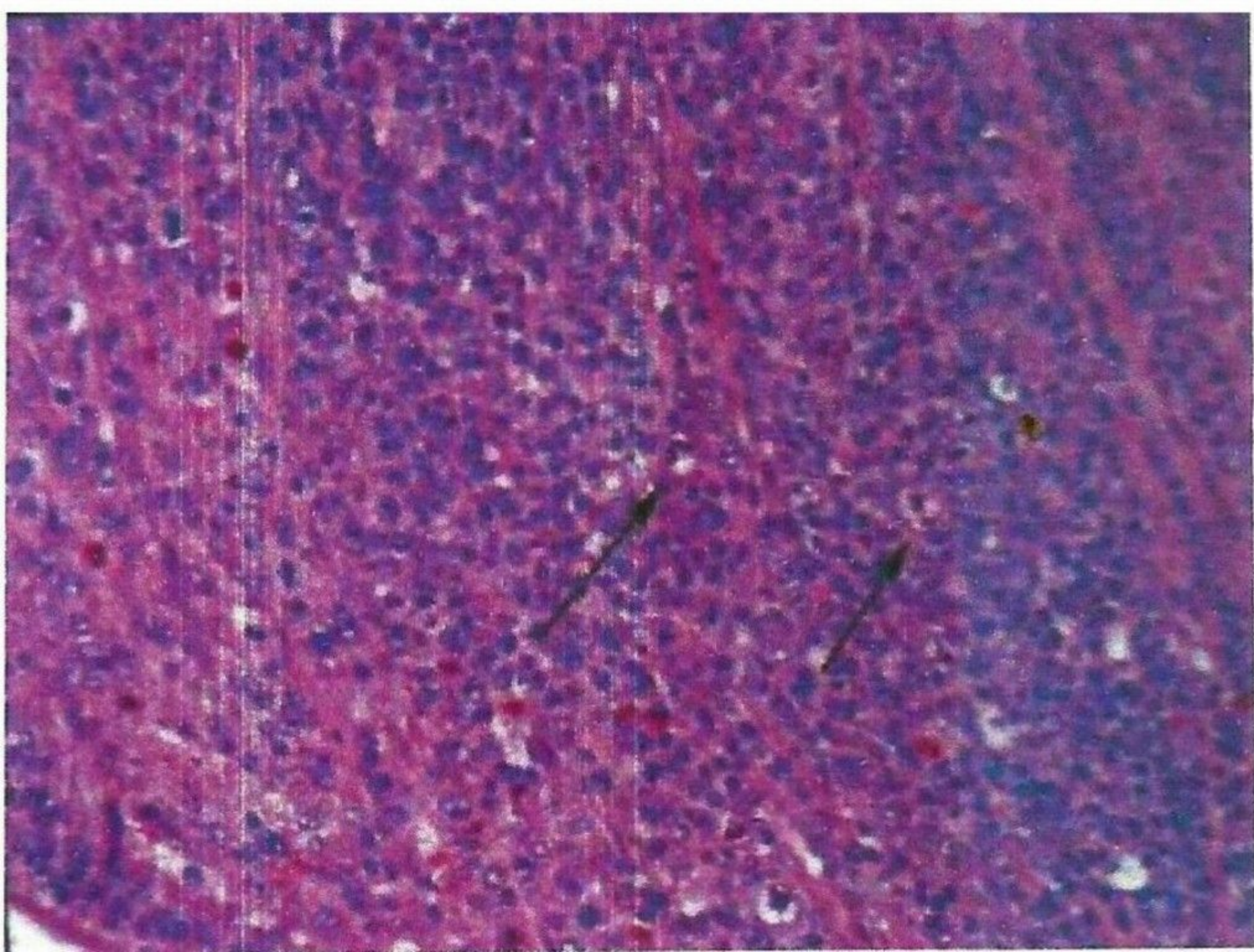

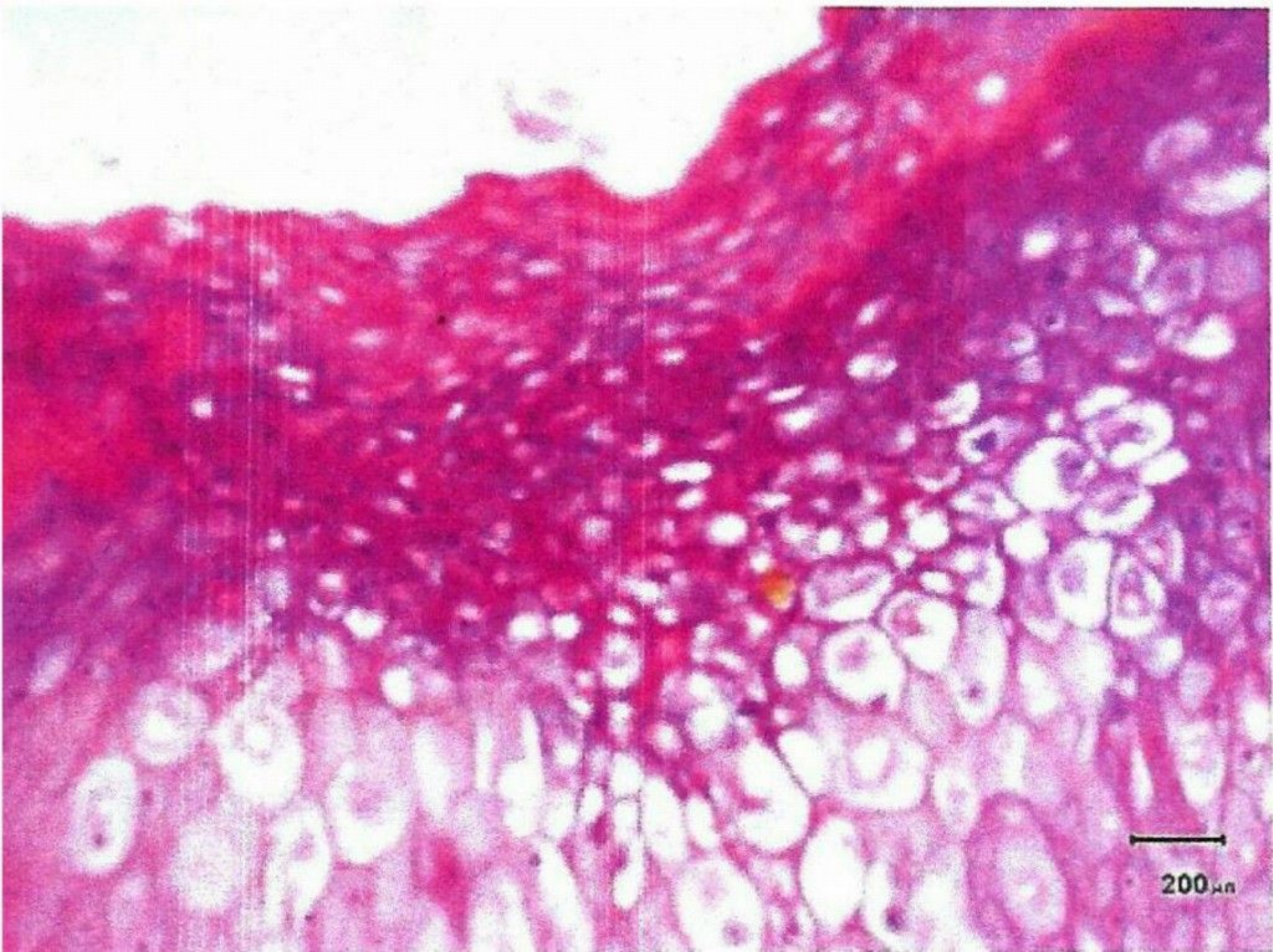

200 μm

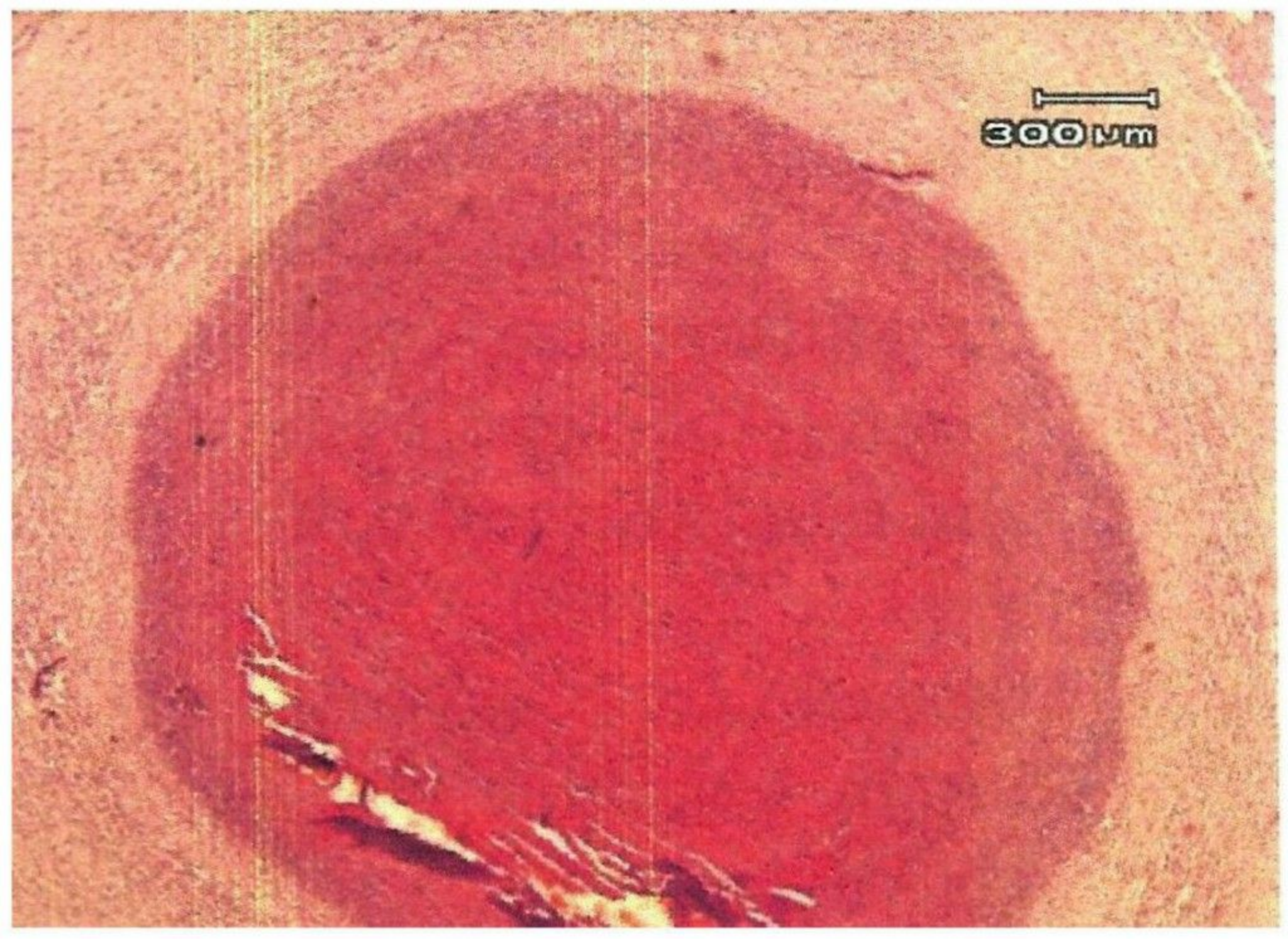






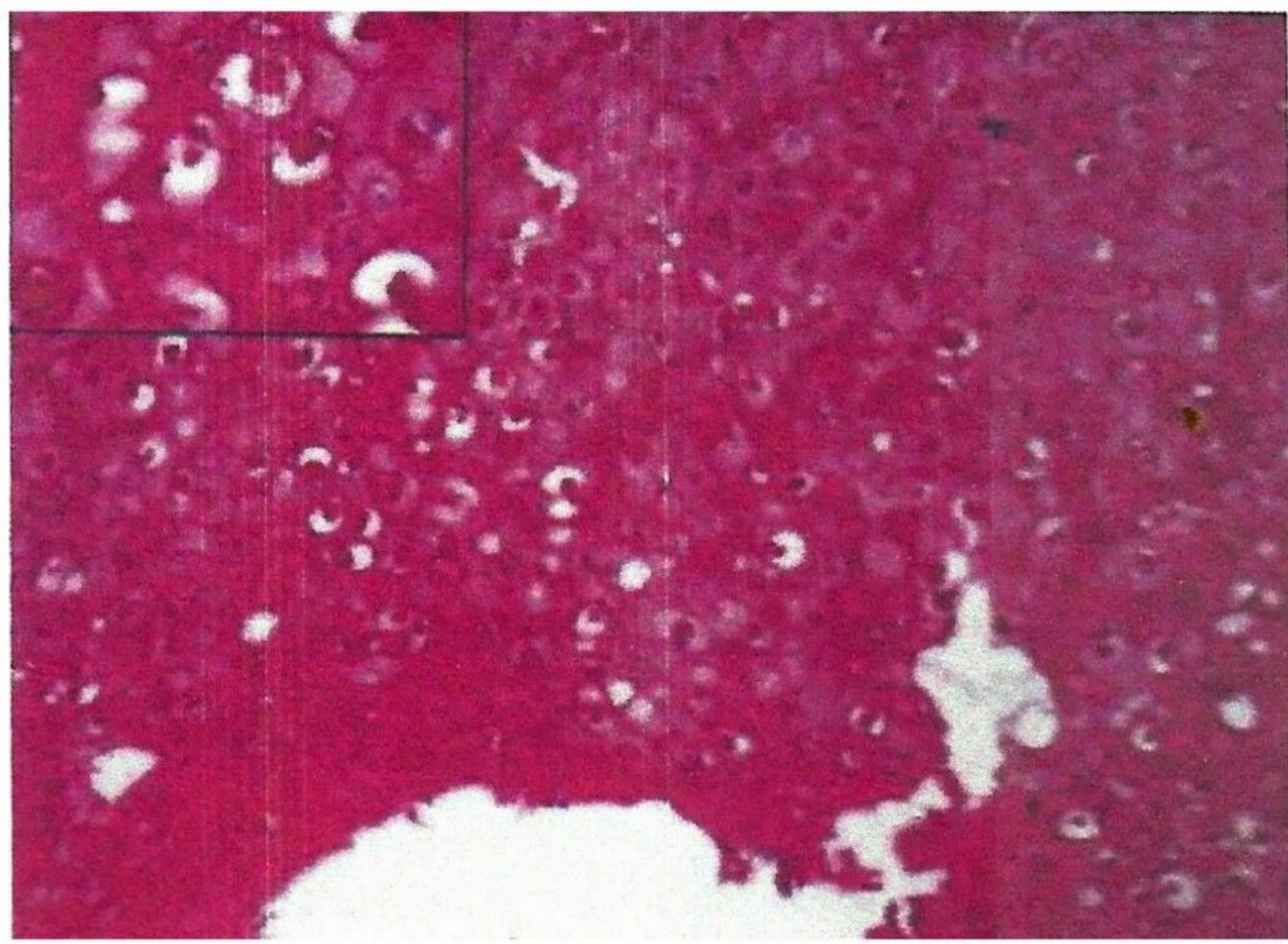

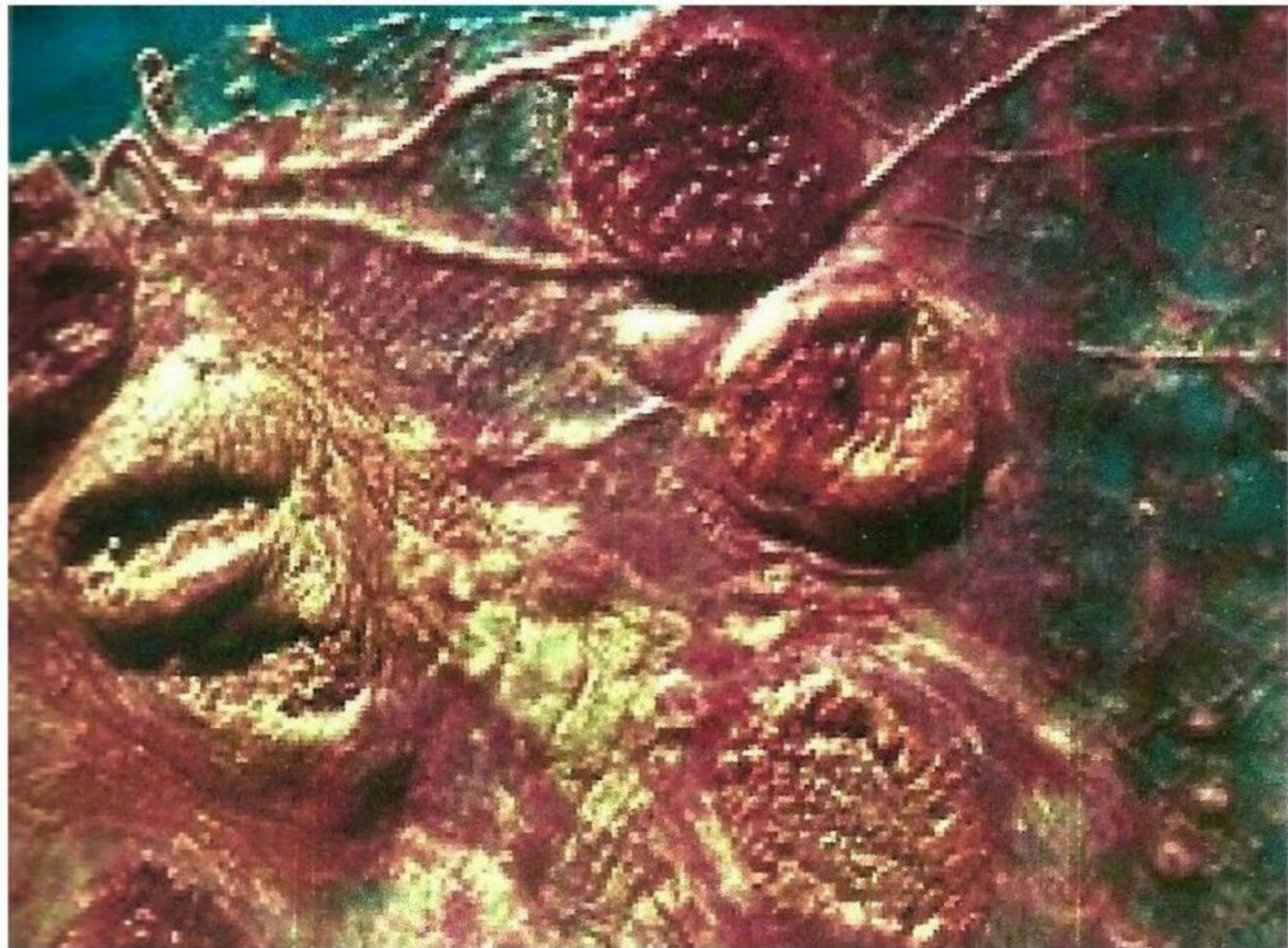

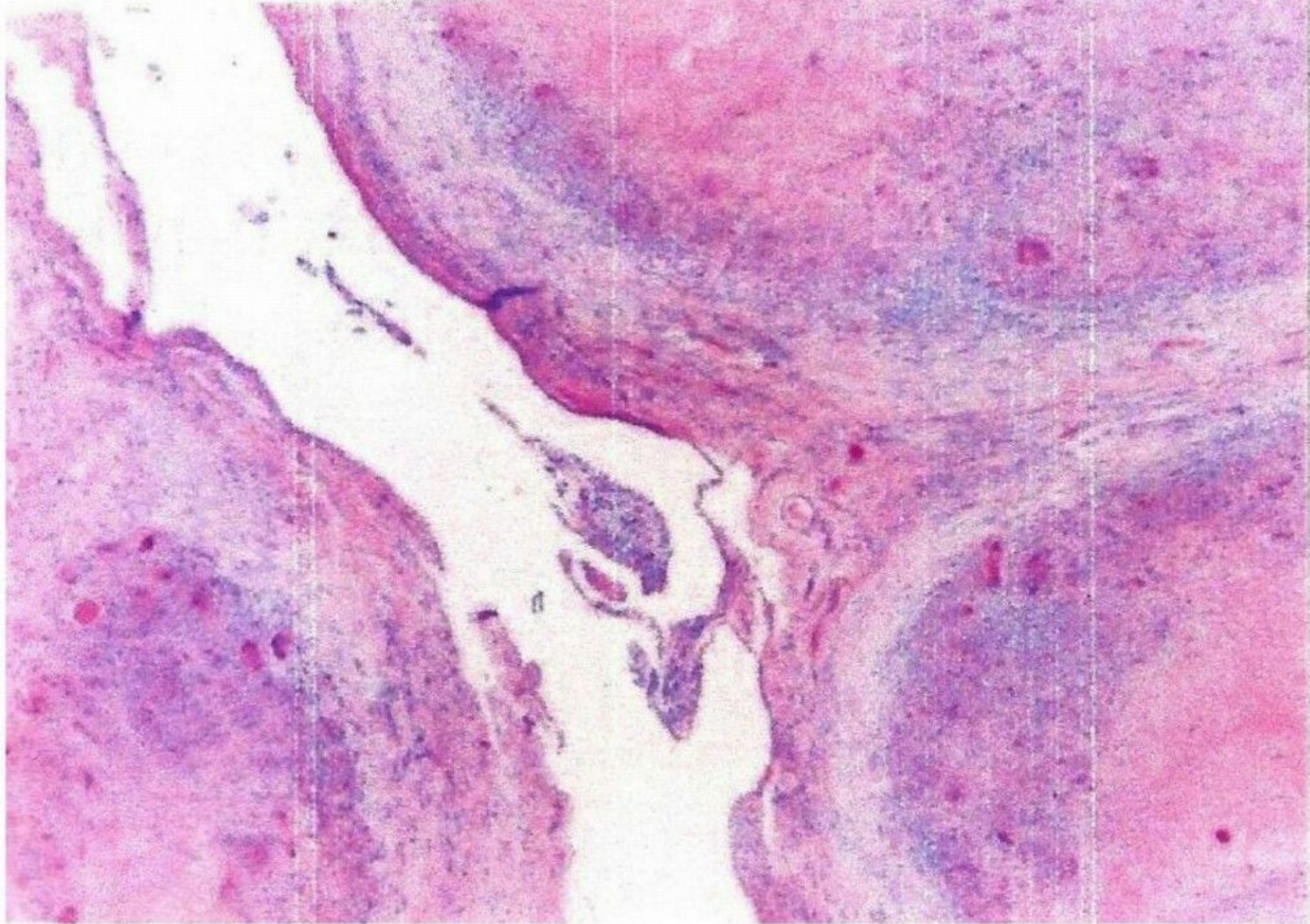

300  $\mu\text{m}$

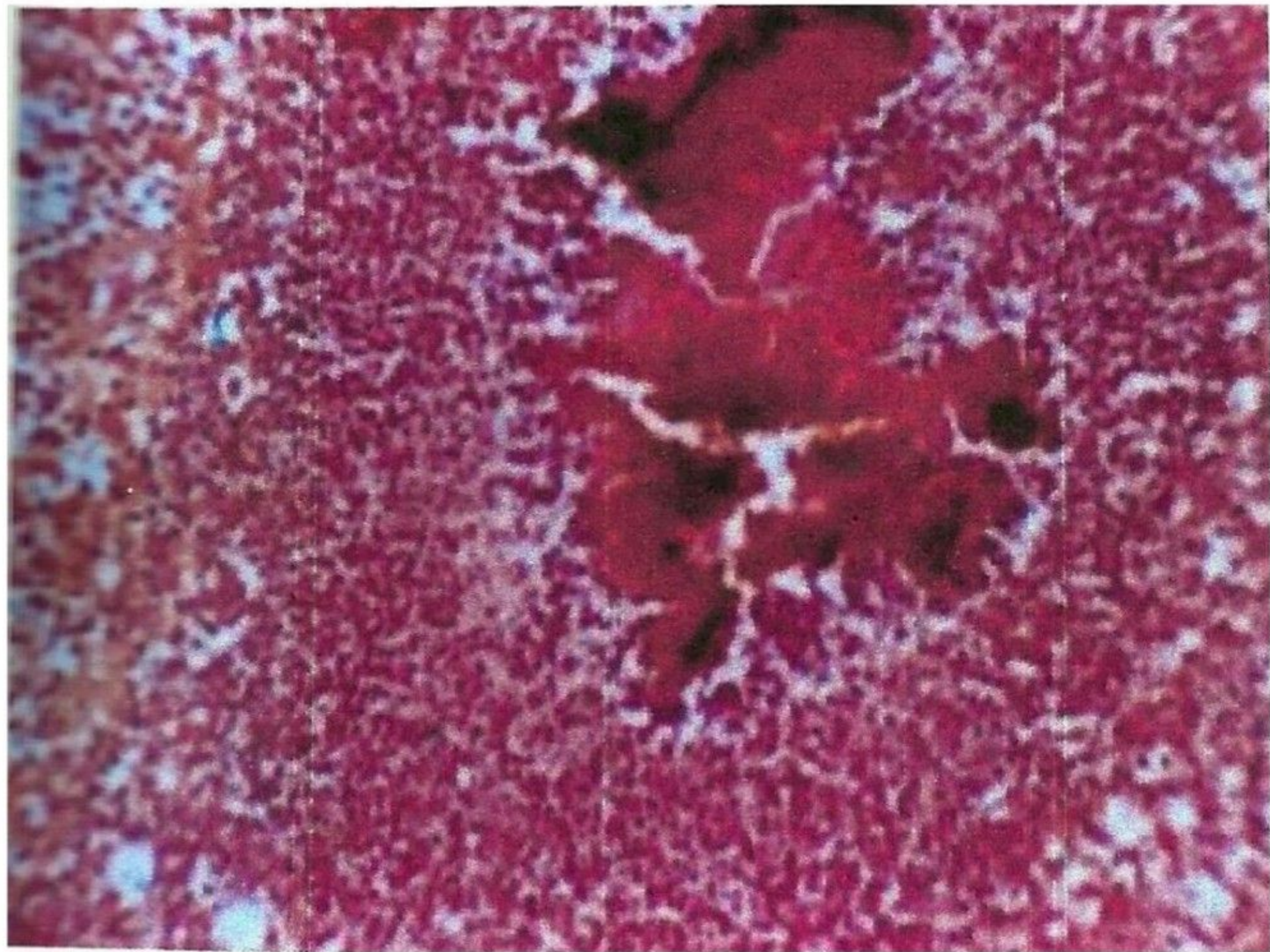

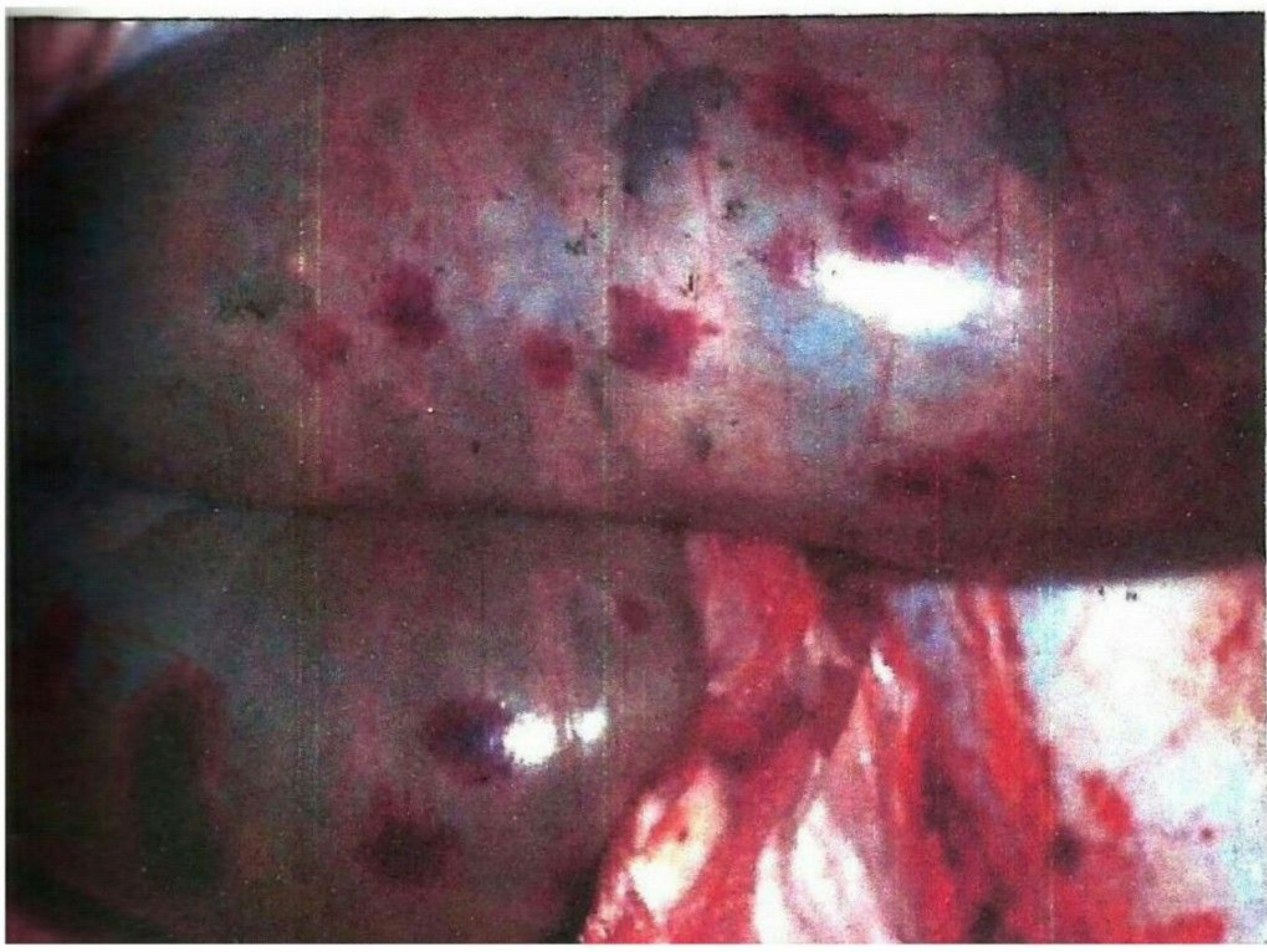

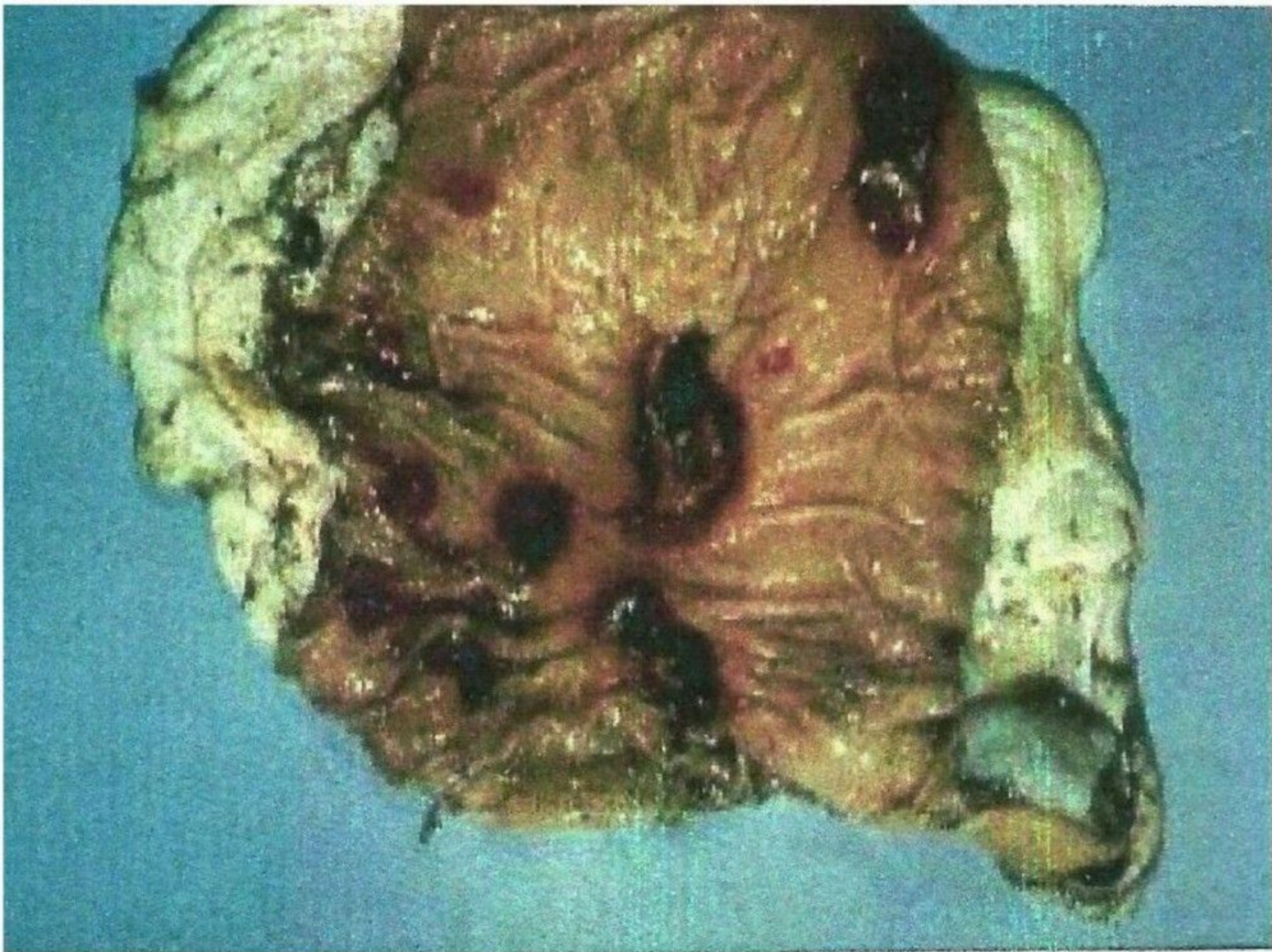

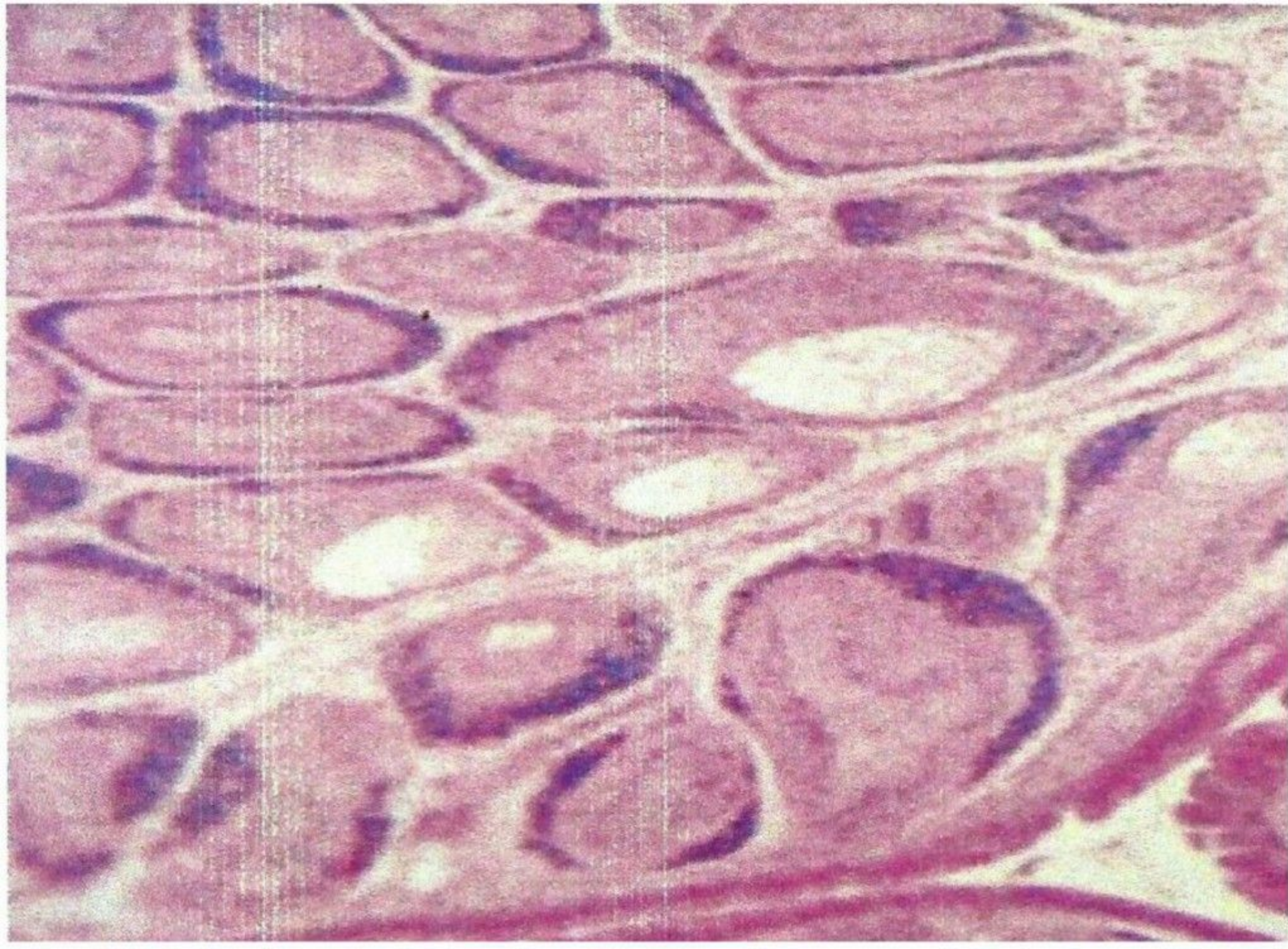

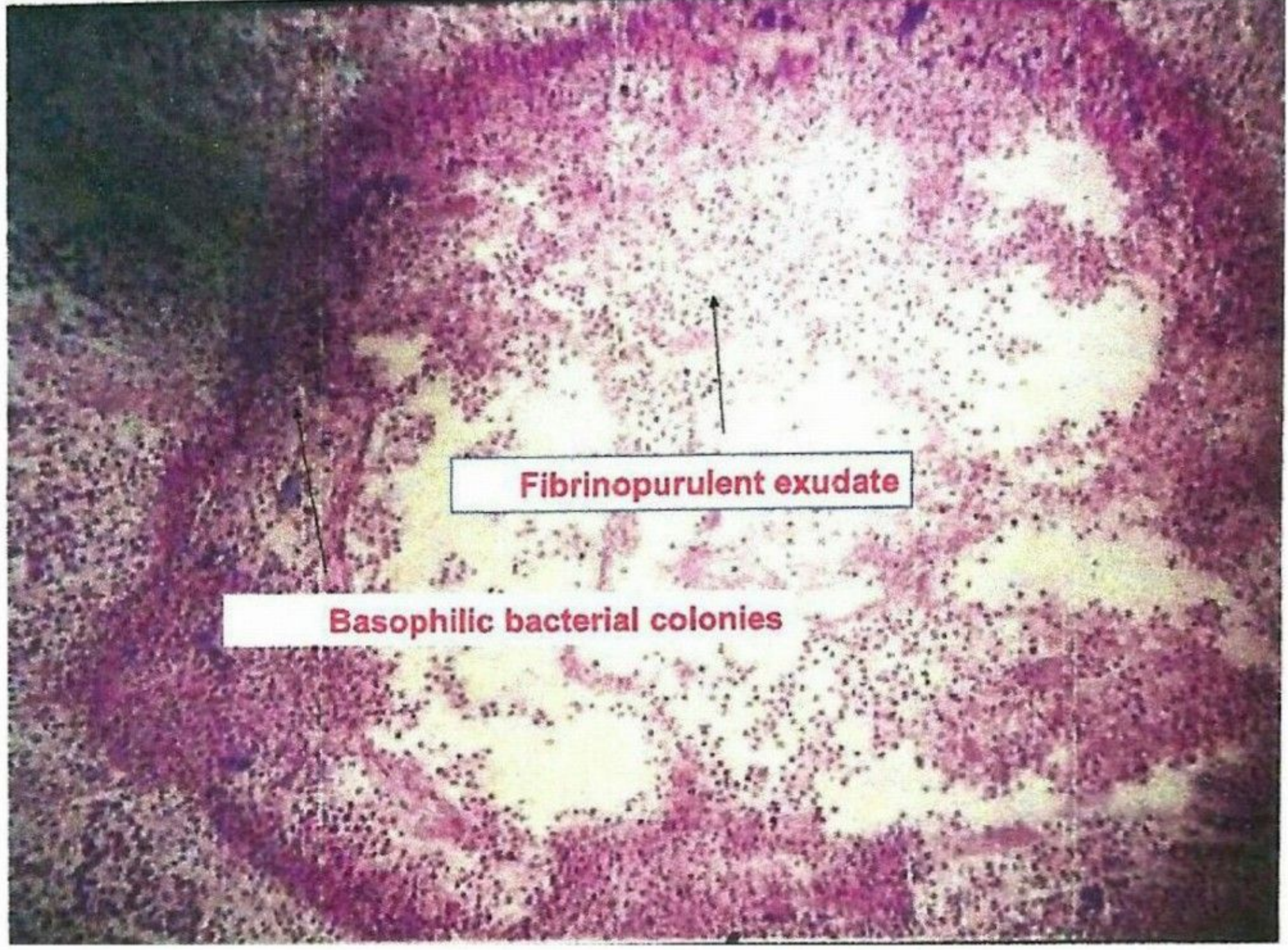

**Fibrinopurulent exudate**

**Basophilic bacterial colonies**

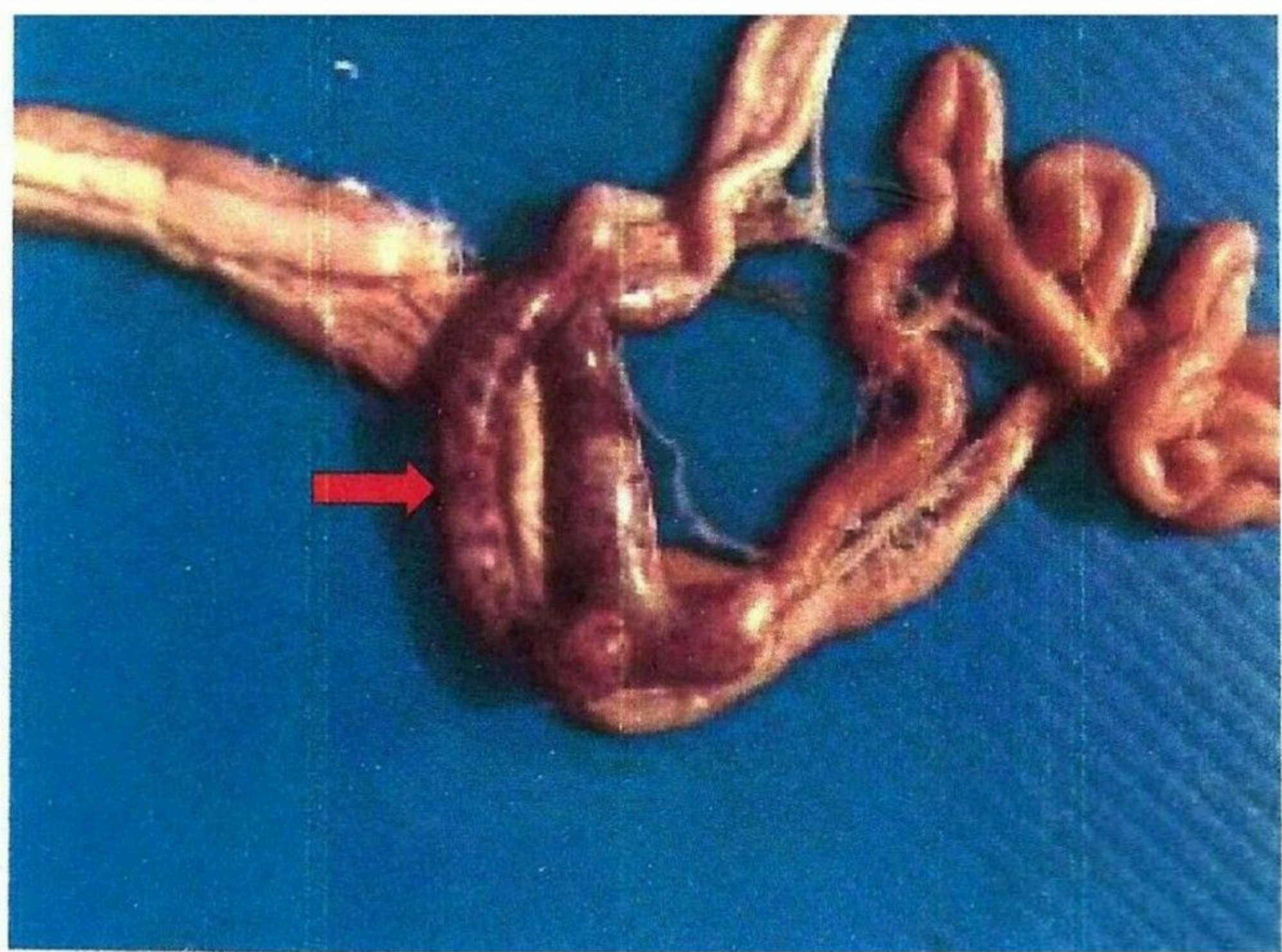

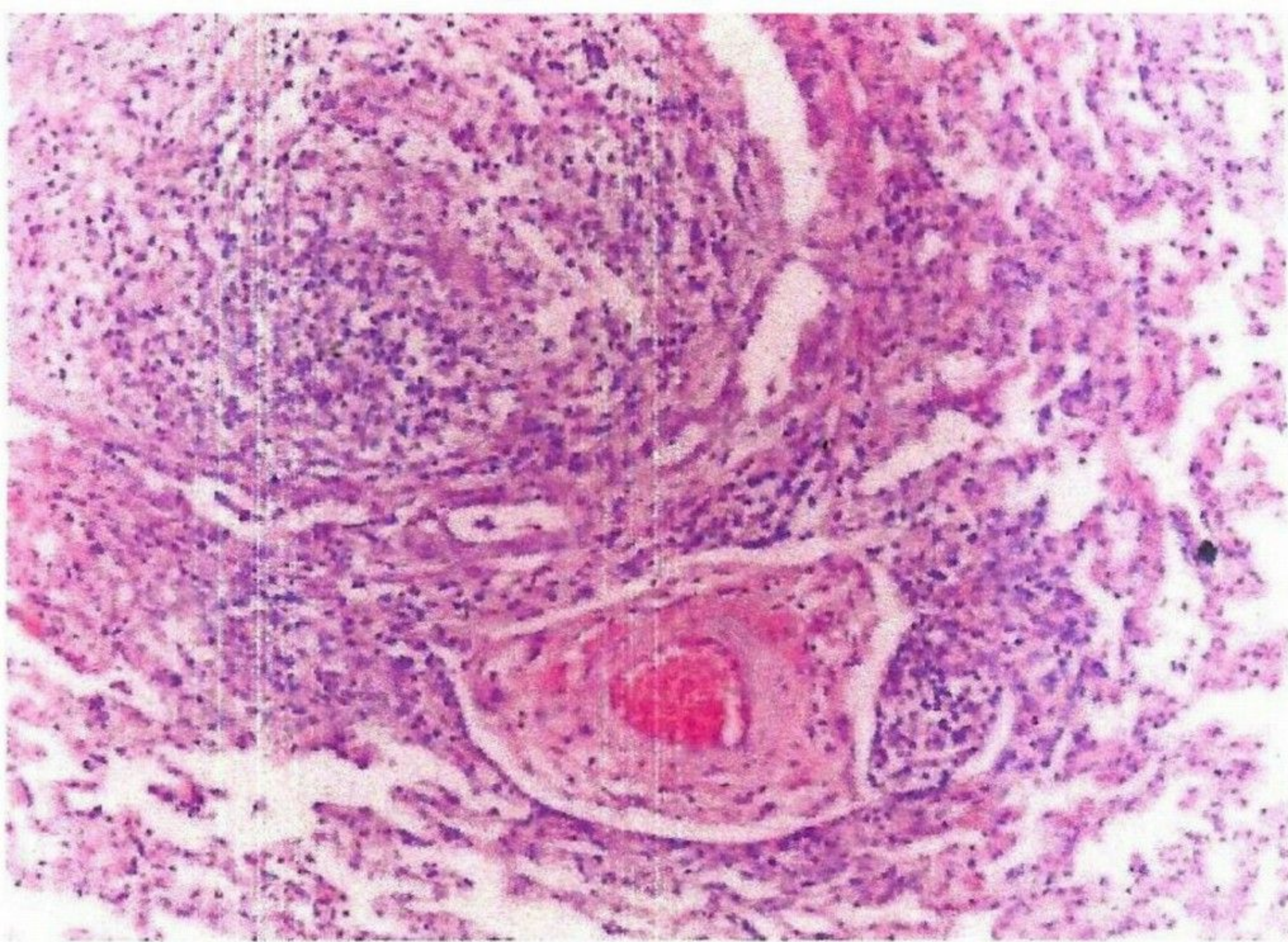

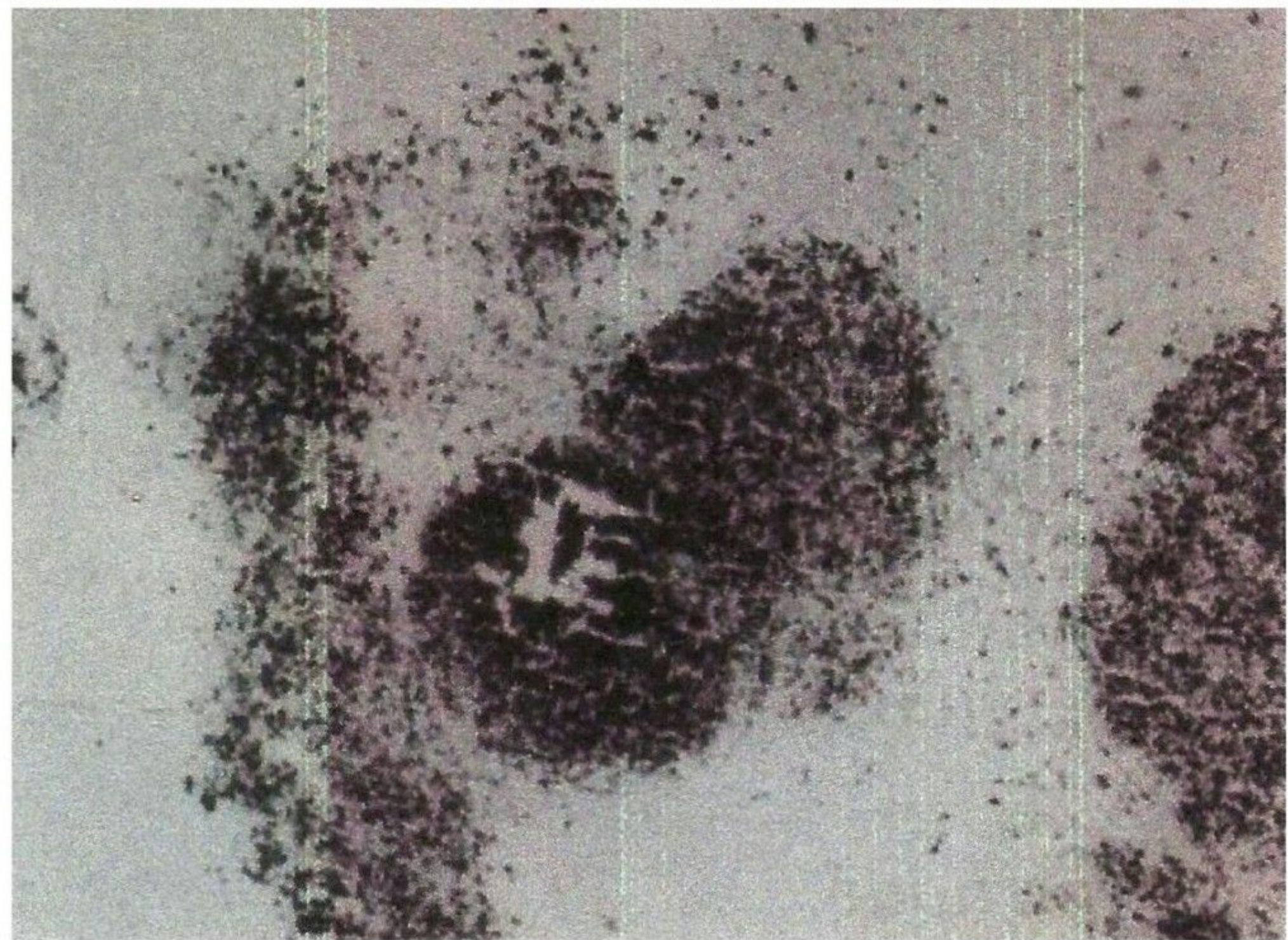

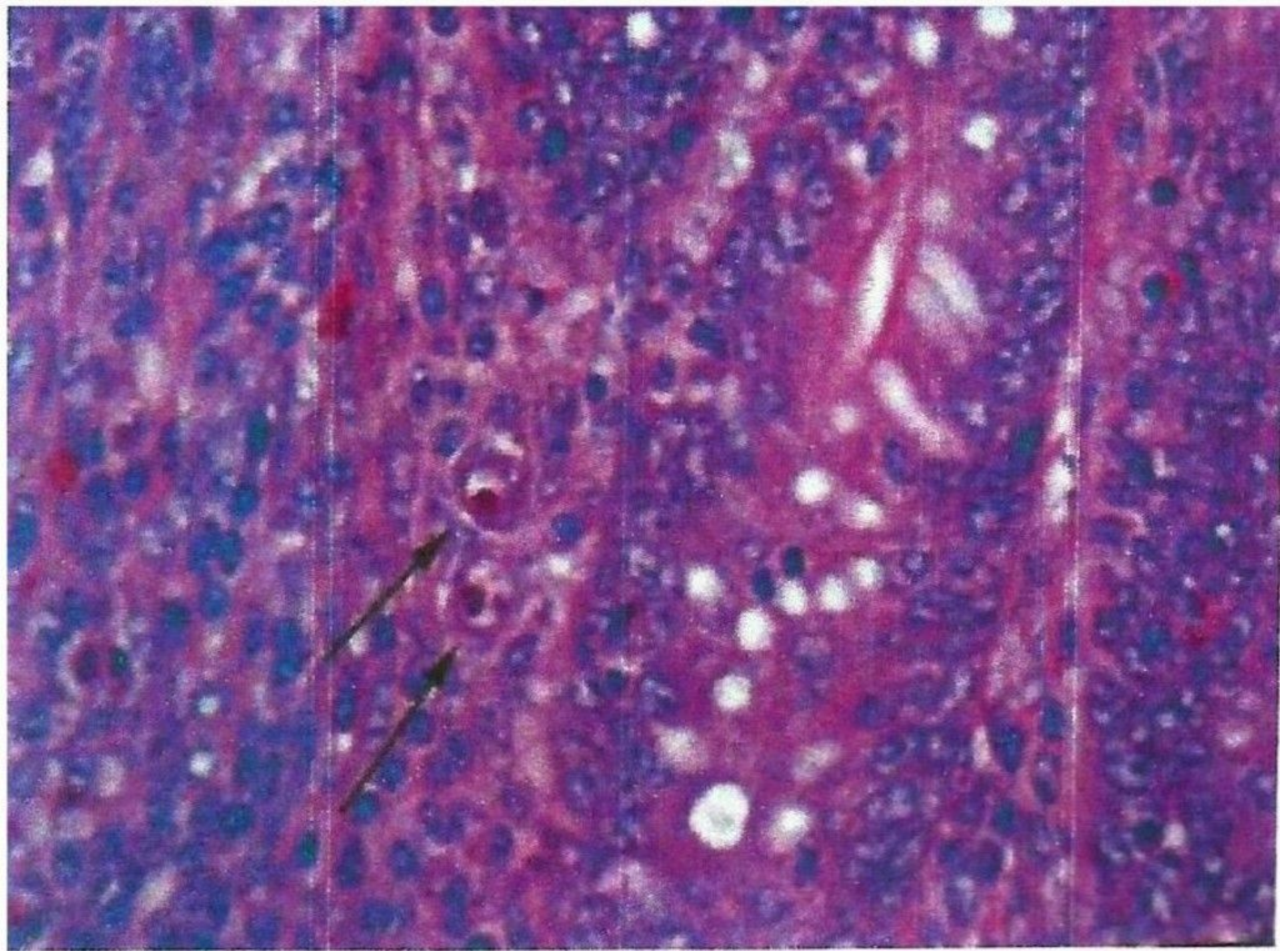

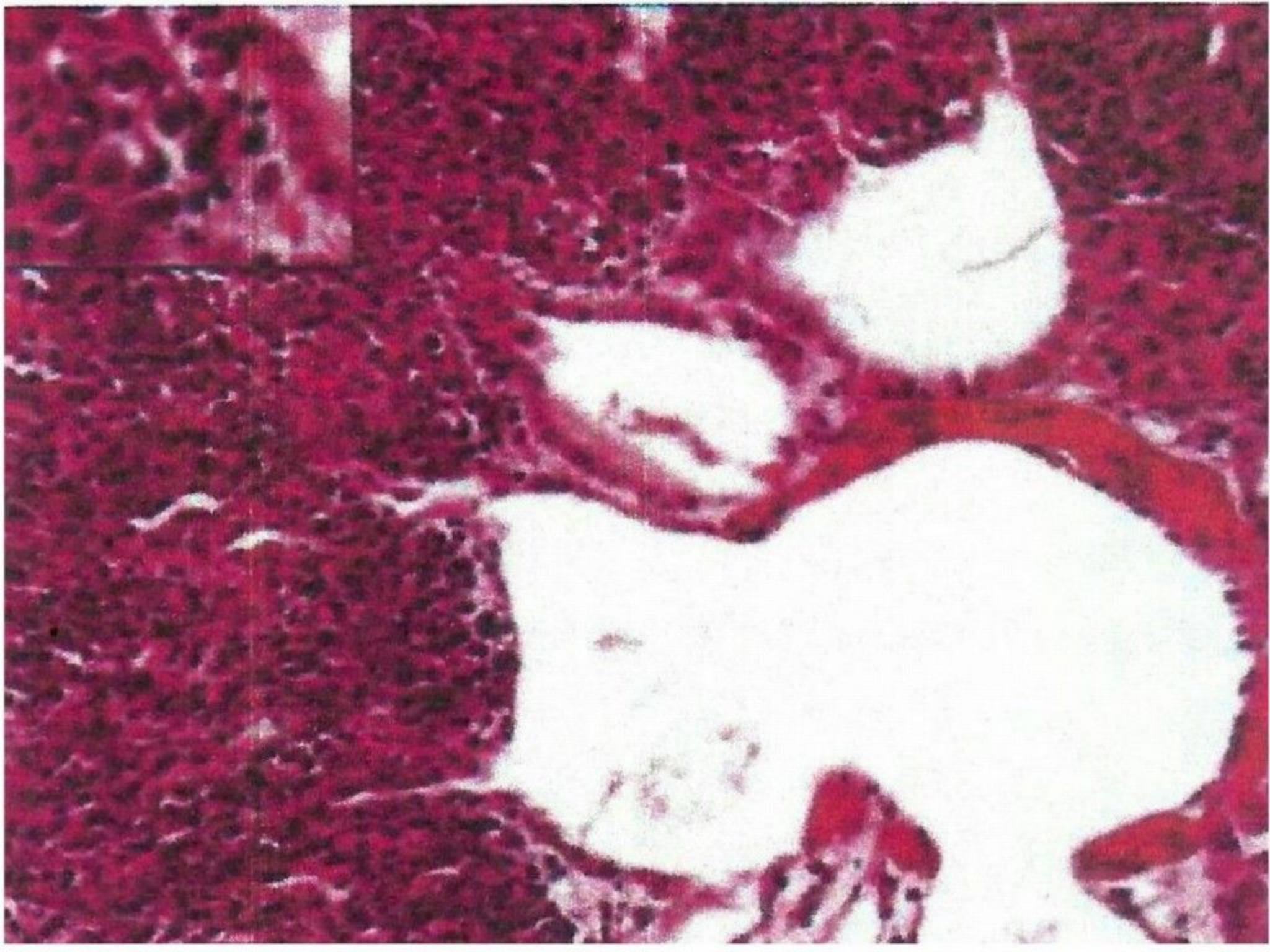

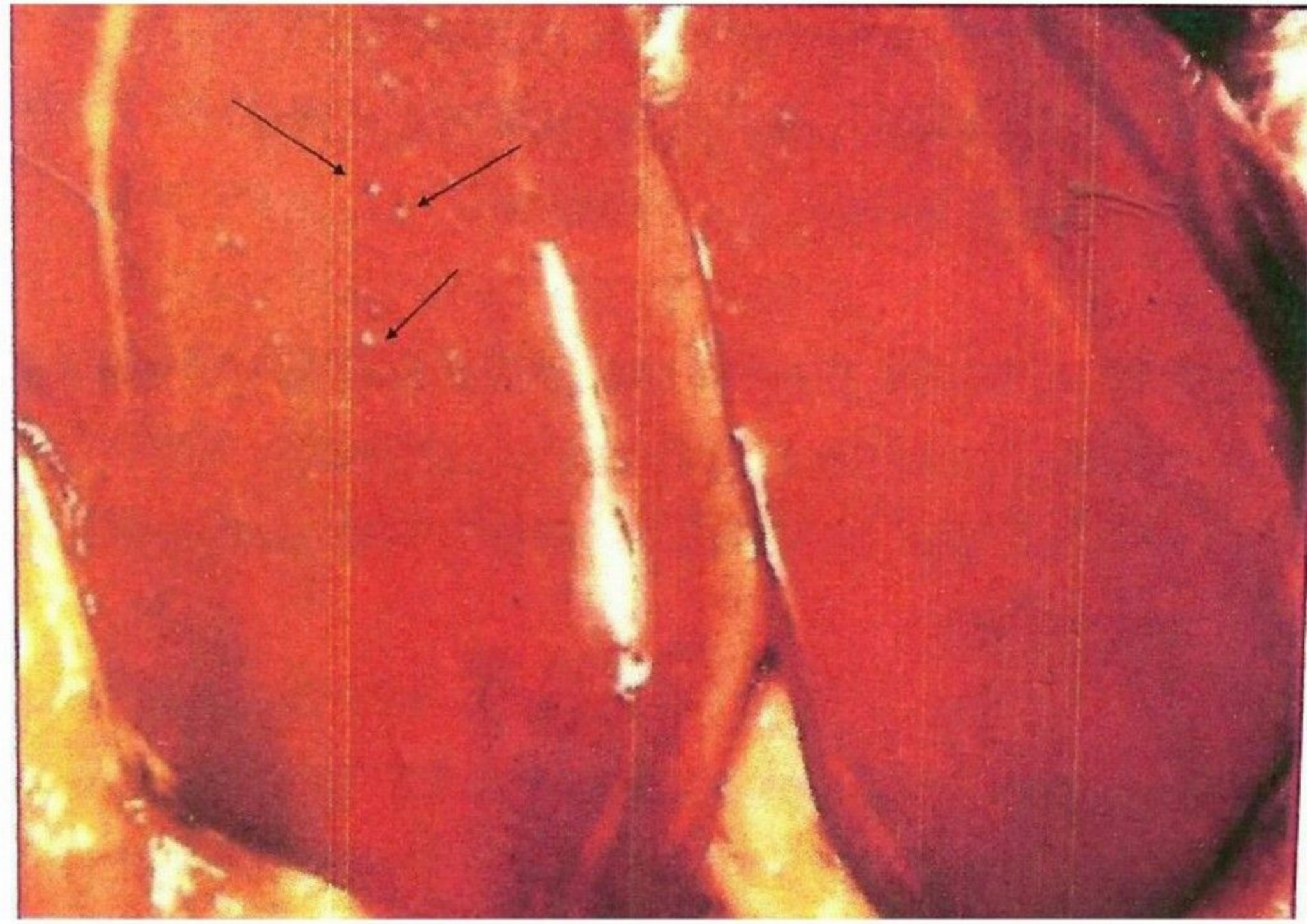

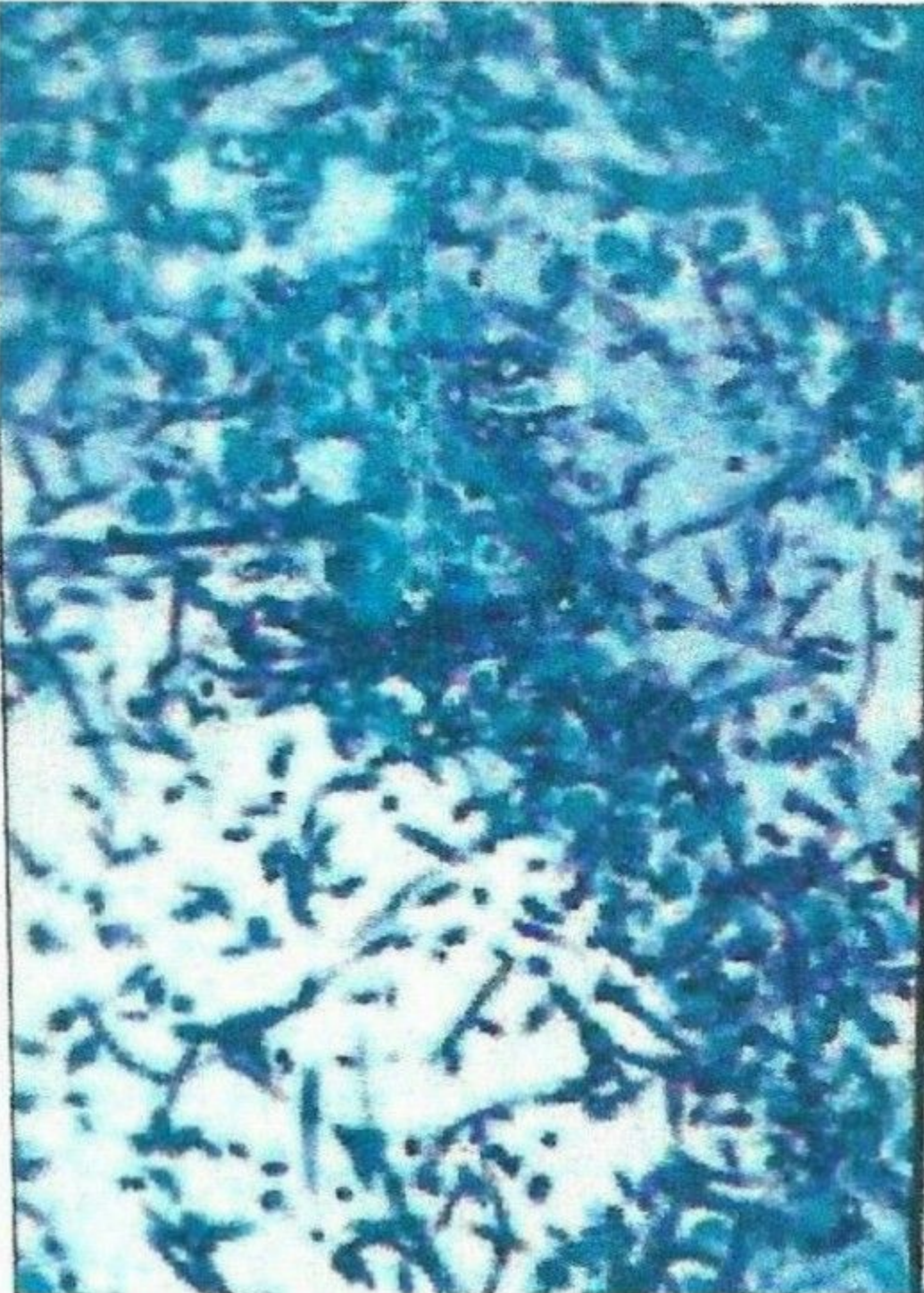

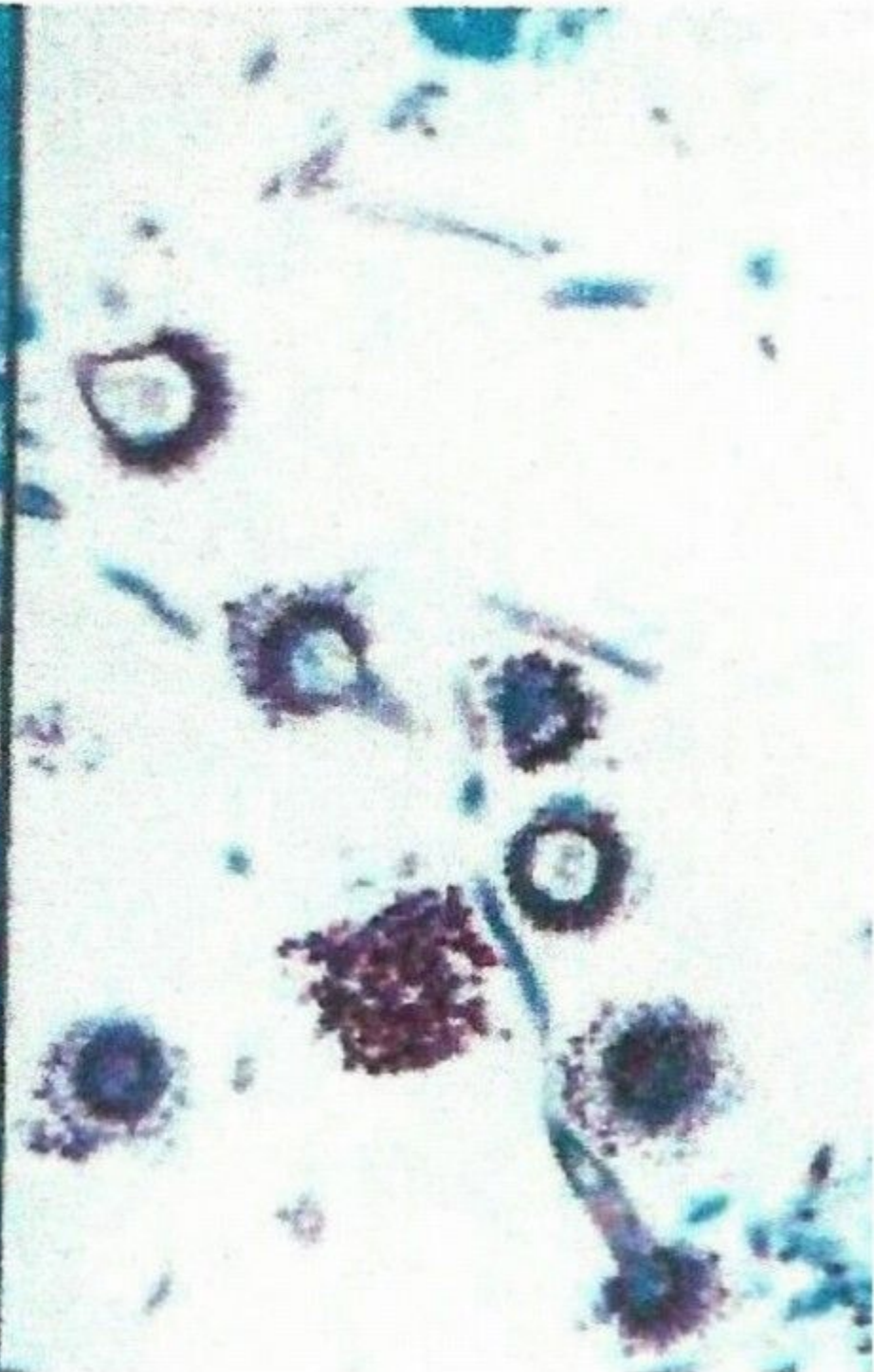

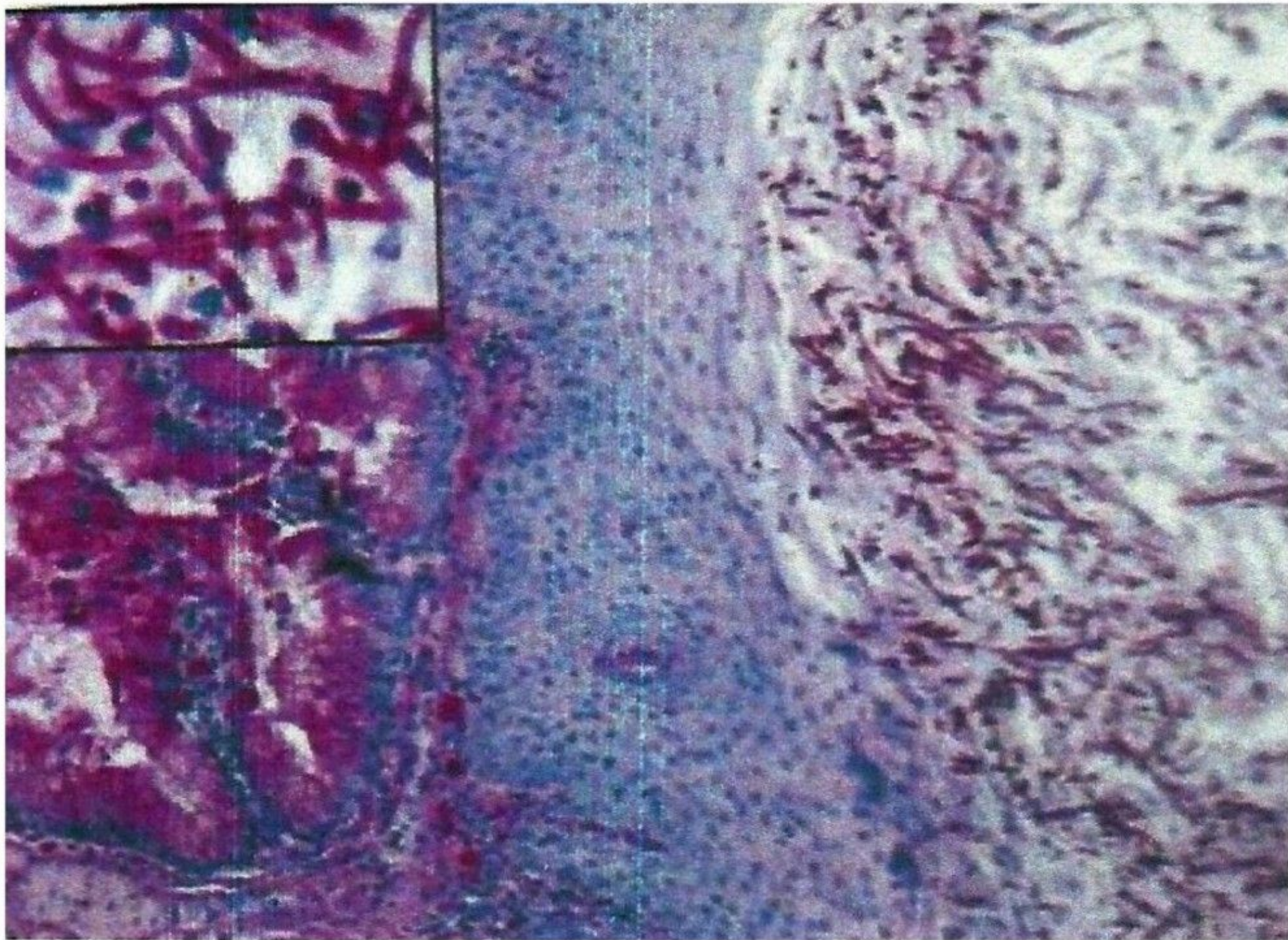

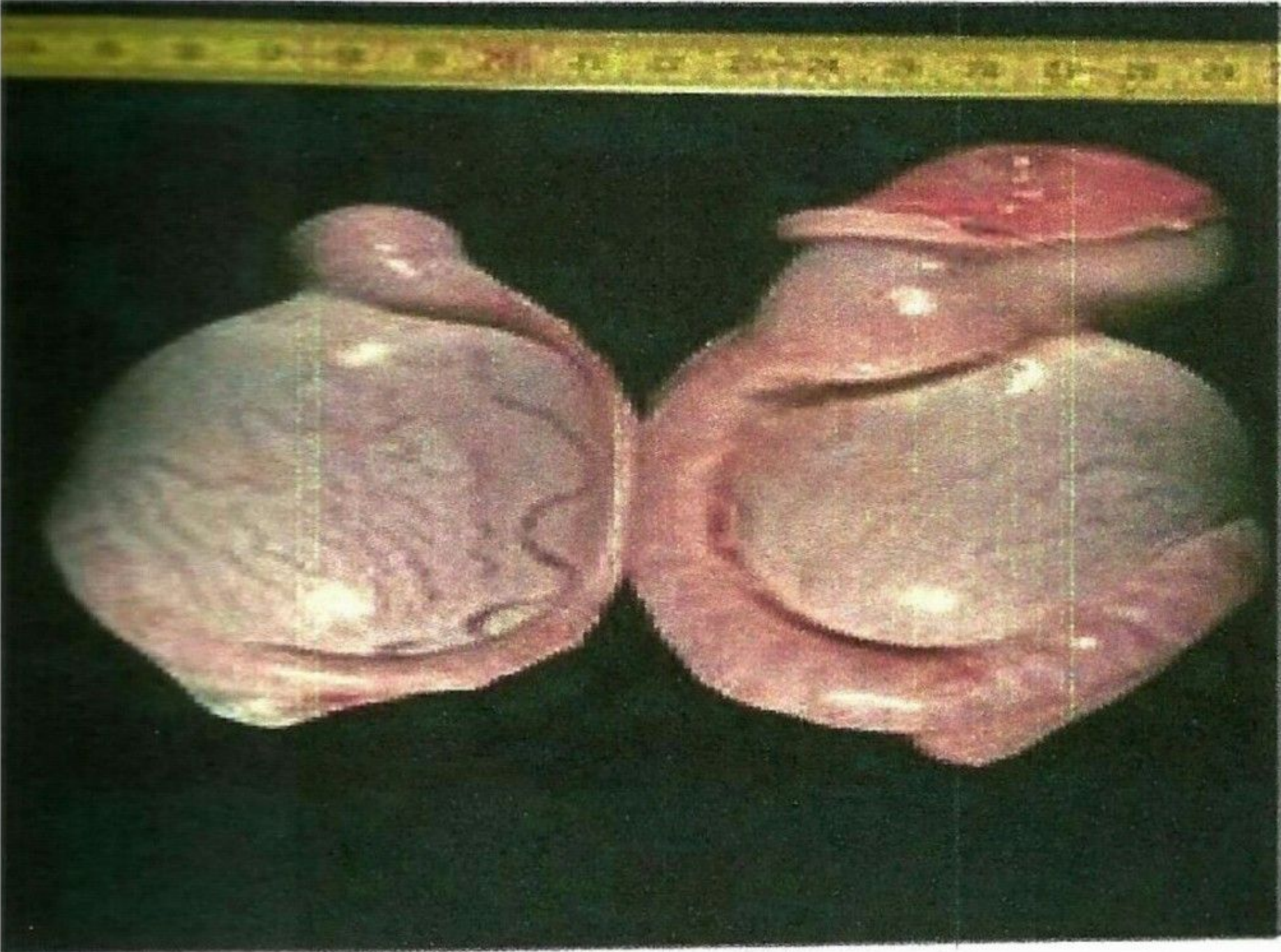

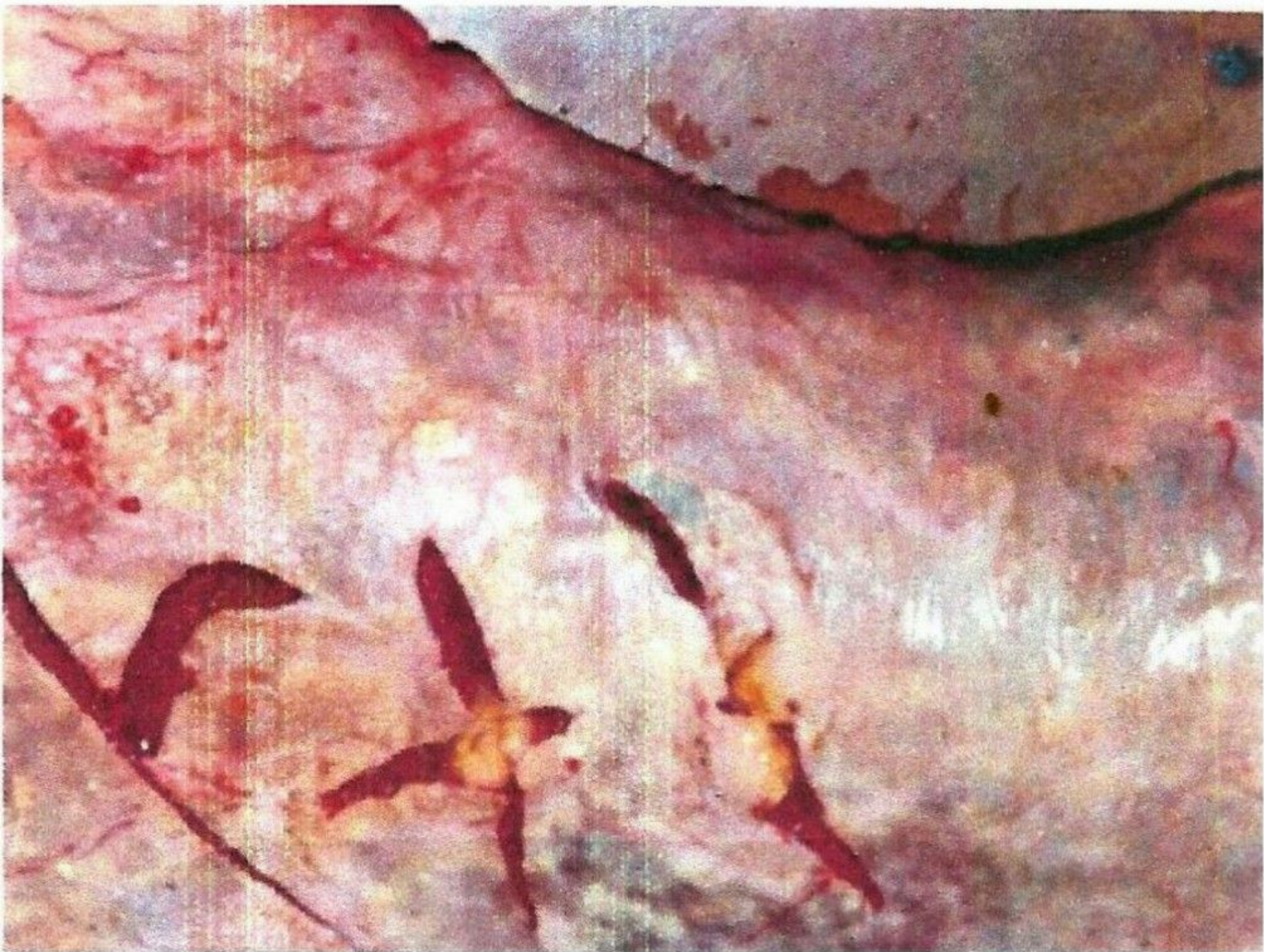

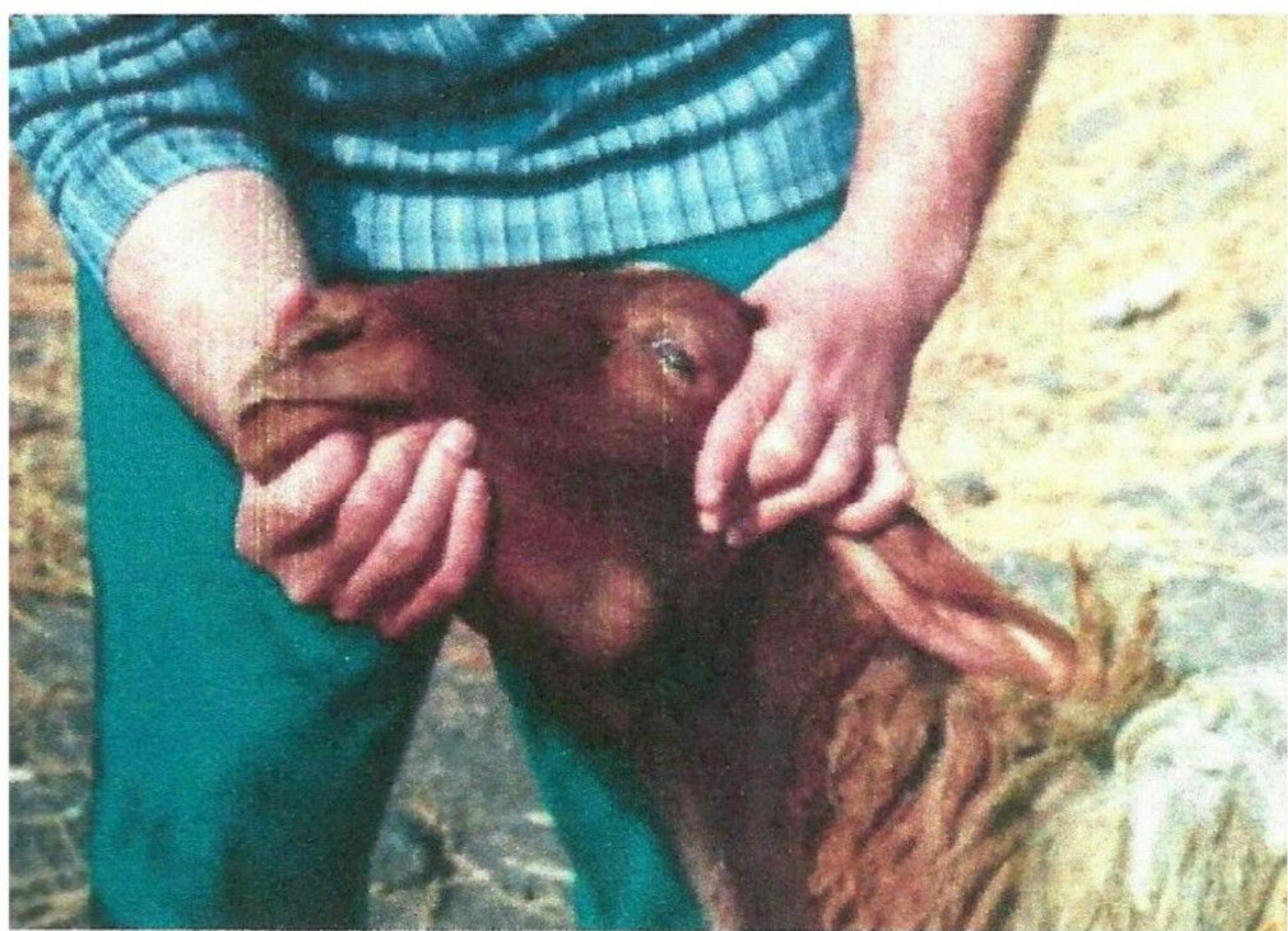

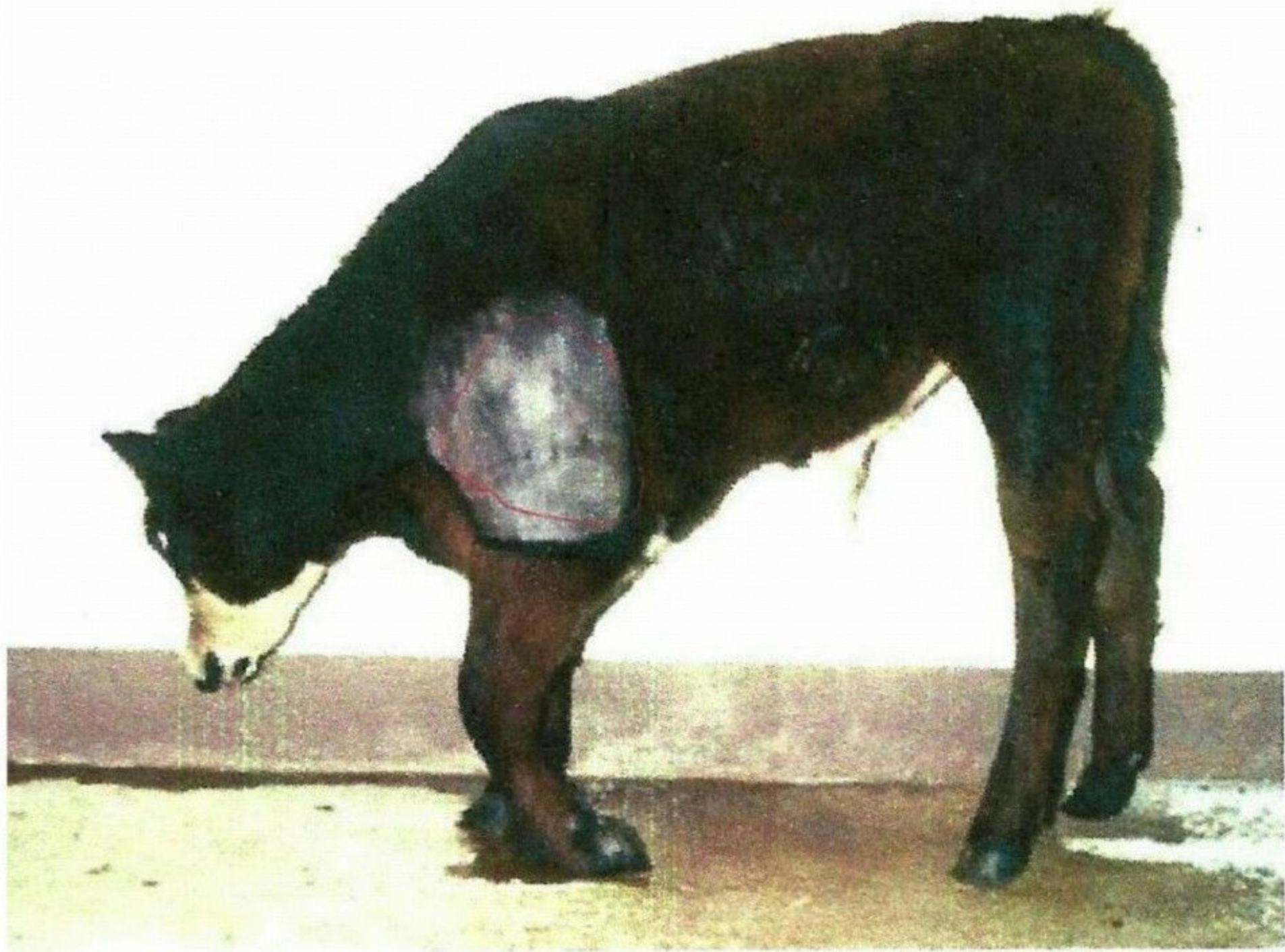

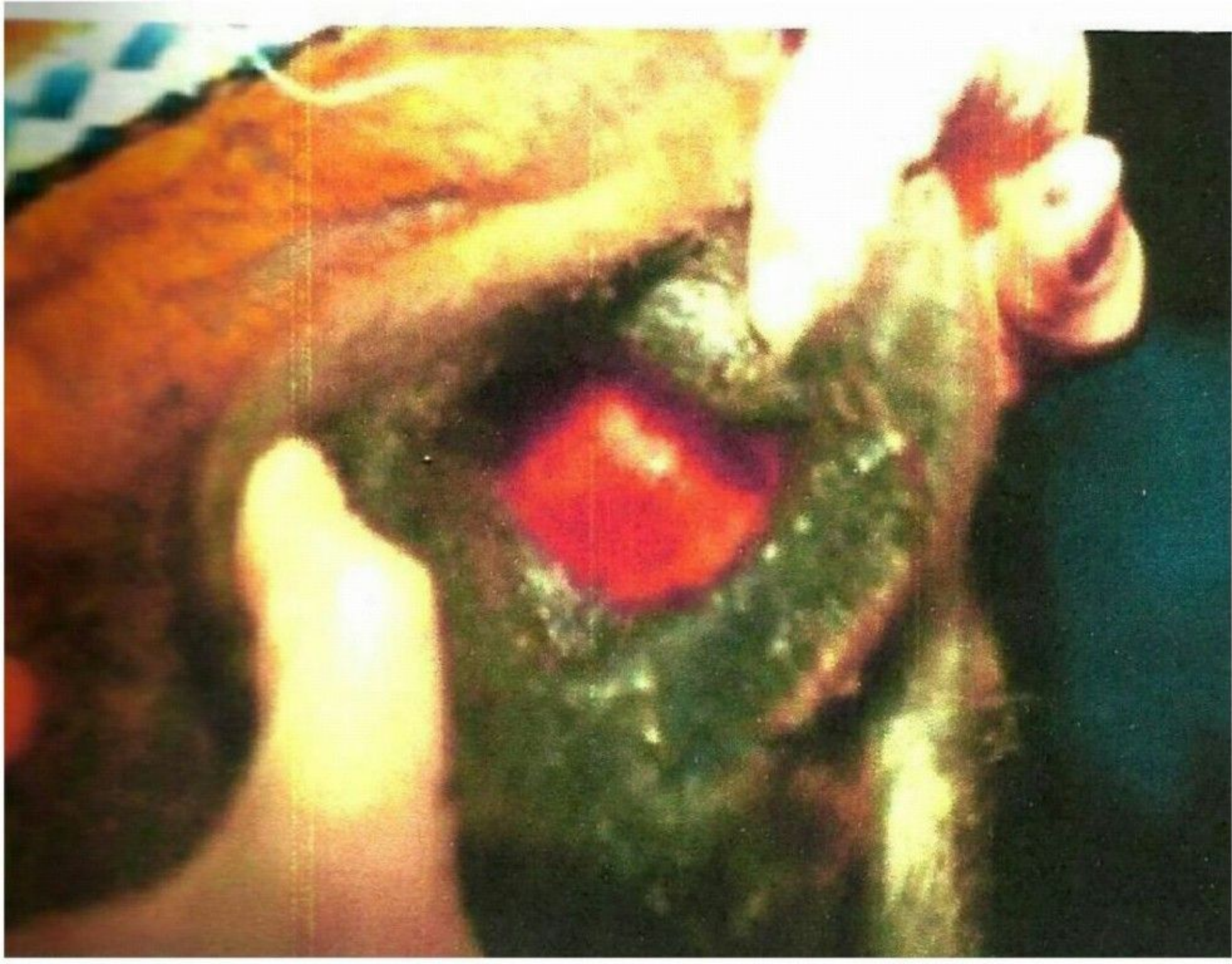

**Fibrinonecrotic material**



**Desquamated epithelium**



**Edema**

